



### Library of Congress Cataloging-in-Publication Data

Names: Suárez López del Amo, Fernando, editor.

Title: Periodontics: The Complete Summary / edited by Fernando Suárez López del Amo.

Description: Batavia, IL: Quintessence Publishing Co, Inc, [2021] | Includes bibliographical references and index. | Summary: "Textbook covers a broad range of topics to prepare aspiring periodontists for exams as well as dental practice, including vocab words, tables, diagrams, and illustrations for additional context"-- Provided by publisher.

Identifiers: LCCN 2020007624 (print) | LCCN 2020007625 (ebook) | ISBN 9780867159608 (softcover) | ISBN 9781647240301 (ebook) | ISBN 9781647240318 (ebook)

Subjects: MESH: Periodontal Diseases | Periodontium | Periodontics--methods | Study Guide

Classification: LCC RK450.P4 (print) | LCC RK450.P4 (ebook) | NLM WU 18.2 | DDC 617.6/32--dc23

LC record available at https://lccn.loc.gov/2020007624 LC ebook record available at https://lccn.loc.gov/2020007625



© 2021 Quintessence Publishing Co, Inc

Quintessence Publishing Co, Inc 411 N Raddant Road Batavia, IL 60510 www.quintpub.com

### 5 4 3 2 1

All rights reserved. This book or any part thereof may not be reproduced, stored in a retrieval system, or transmitted in any form or by any means, electronic, mechanical, photocopying, or otherwise, without prior written permission of the publisher.

Editor: Marieke Zaffron Design: Sue Zubek Production: Sarah Minor

Printed in the USA



# PERIODONTICS The Complete Summary

### **Edited by**

### Fernando Suárez López del Amo, DDS, MS

Private Practice Tacoma, Washington

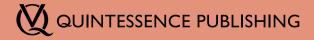



### **CONTENTS**

Foreword vi Preface vii Contributors viii

- 1 Anatomy 1
- **2** Examination and Diagnosis 11
- 3 Gingivitis and Periodontitis 24
- 4 Risks 35
- **5** Local Anatomical and Contributing Factors 43
- 6 Occlusal Trauma 67
- 7 Prognosis 79
- **8** Treatment Planning 86
- 9 Nonsurgical Therapy 98
- **10** Surgical Nonregenerative Therapy 107
- 11 Surgical Regenerative Therapy 118
- **12** Tissue Engineering 132
- 13 Periodontal Chemotherapeutics 144

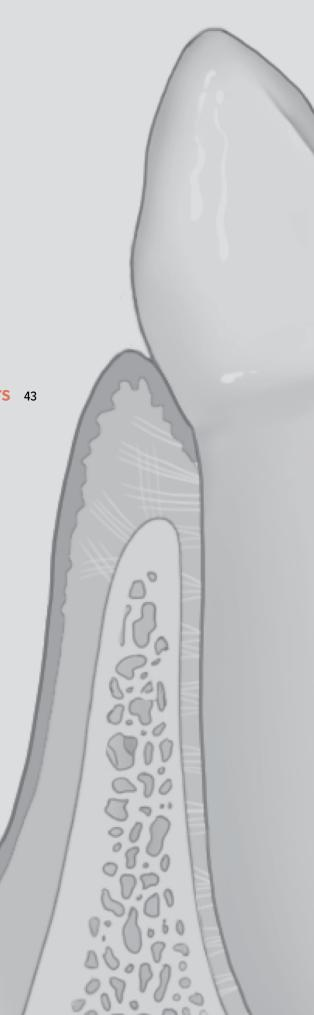

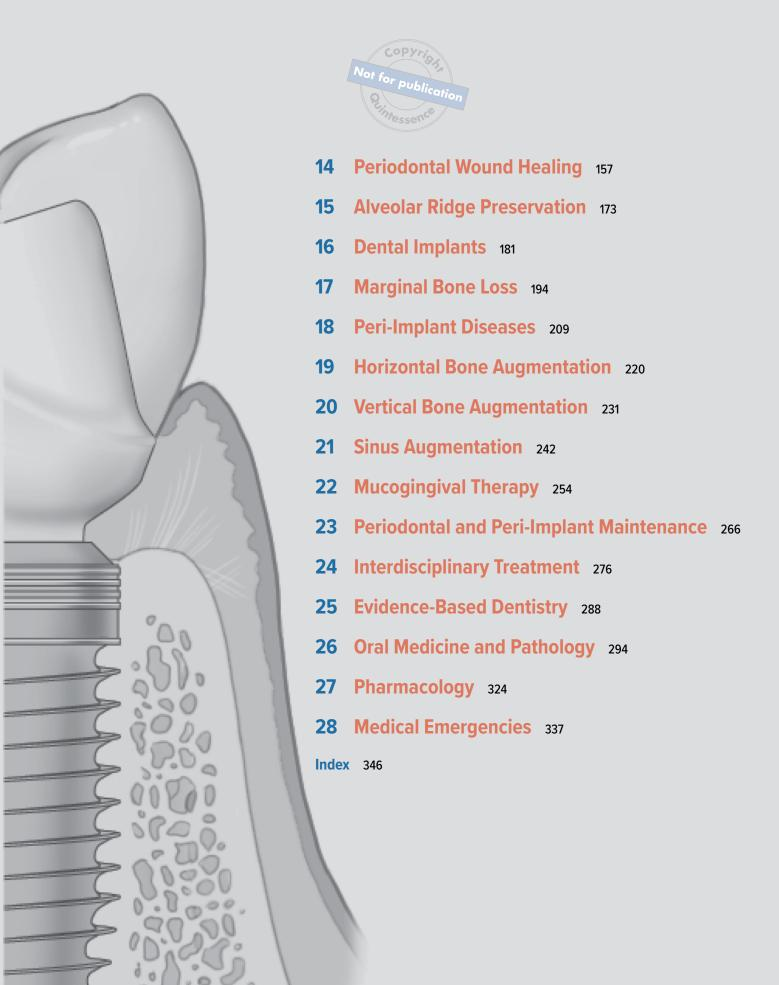

# FOREWORD

In this day and age, an overwinding influx of information is flooding the scientific literature. Separating wheat from chaff can be an arduous and demanding task for any oral health care professional, expert or novice, when reviewing the best available evidence in the fields of periodontics and oral implantology. A well-curated and comprehensive compilation of essential knowledge can be an invaluable compass to navigate what may seem to be an insurmountable ocean of data and concepts.

That is why I enthusiastically applaud Dr Fernando Suárez López del Amo for his vision and dedication in leading the efforts that have culminated in making this book, *Periodontics: The Complete Summary*, a reality. Knowing Fernando for more than a decade now, I have truly enjoyed witnessing his development and inexorable growth in becoming an excellent clinician, outstanding scholar, and tremendously effective teacher. It is rare for an individual of such virtues to also seek to engage and elevate the profession by generating quality didactic materials. This textbook is a clear representation of Fernando's commitment.

Spanning from the anatomy of periodontal and peri-implant structures to the management of medical emergencies, this book contains a cleverly weaved sequence of meticulously selected topics covering the most relevant literature pertaining to the diagnosis, prevention, and treatment of common periodontal and peri-implant diseases and conditions. Readers will notice that a great deal of attention was paid to scrupulously select and present pertinent information stemming both from classic and contemporary literature sources, providing it in a succinct and understandable manner. Although this book is primarily geared to serve as a guide for students throughout their formal training and in their preparation for standardized exams, more experienced professionals will also find it an excellent reference or "refresher" resource.

While Fernando is responsible for its genesis, organization, and successful completion, it must be acknowledged that this book is also the result of a collective endeavor carried out by a marvelous bunch of young and emerging clinicians, researchers, and educators from different geographic locations across the globe. It is exciting to see such a talented group coming together to generate an up-to-date and valuable compendium of foundational knowledge germane to periodontics and oral implantology. Congratulations to all of them for this superb contribution!

With my best wishes,

### Gustavo Avila-Ortiz, DDS, MS, PhD

Professor and Chair Department of Periodontics College of Dentistry University of Iowa Iowa City, Iowa

# PREFACE

The fields of periodontics and oral implantology have greatly and evolved over the last decades. Numerous investigations and developments have redefined the instruments, materials, and techniques used in daily practice, and we, the scientists and clinicians, should always be at the forefront of this continuous evolution. However, while remaining up to date is imperative to provide the best possible patient care, it is of utmost importance to acknowledge and understand the scientific discoveries and investigations previously performed. It is critical to appreciate the lessons learned decades ago to continue with the progression of the periodontal and dental implant fields. For this reason, I decided to embark on this project, and along with the outstanding contribution of a talented group of friends and colleagues, we have created this summary aimed at describing the underlying scientific basis and rationale for the numerous challenges and decisions that periodontists face in clinical practice. Special attention was given to provide the fundamental classic literature as well as newer and more current evidence.

The information presented in this book is a comprehensive review of the most essential knowledge pertaining to the different aspects of periodontics and oral implantology. From anatomy to medical emergencies, the 28 chapters summarize topics related to diagnosis, nonsurgical and surgical therapy, guided tissue regeneration, dental implants, and oral pathology. Students in the dental and periodontal fields will find this book of utmost value during their training. Nevertheless, this book was also conceived with the objective of being a source of information and consultation guide for more senior professionals, including investigators and clinicians.

### **ACKNOWLEDGMENTS**

First, I would like to thank my parents, Antonio and Mónica, for their unconditional love, endless support, and encouragement. For showing me that with passion and sacrifice, everything is possible. I also want to thank Morgan for her love, patience, and support throughout these years from when the idea of creating the book first originated until the final chapter was proofread. I would most like to thank my mentors in Spain and at the University of Michigan, who instilled in me the love for this profession. I have been tremendously fortunate to have mentors throughout my career who have not only taught me dentistry and periodontics, but also served as inspiration and role models. Last but not least, I deeply thank all the authors and coauthors that have collaborated on this project. Their hard work and dedication have made the completion of this book possible. I also want to thank the staff of Quintessence Publishing and particularly Bryn Grisham, as well as Marieke Zaffron for her excellent work editing this book.

# CONTRIBUTORS



Periodontist
Department of Periodontics
Jaber Al Ahmad Al Sabah Dental Specialty
Center
Shuhada, Kuwait

### Farah Asa'ad, BDS, MSc, PhD

Postdoctoral Researcher Department of Biomaterials Institute of Clinical Sciences Sahlgrenska Academy University of Gothenburg Gothenburg, Sweden

### Federico Ausenda, DDS, MS

Visiting Assistant Professor Department of Periodontology School of Dental Medicine Tufts University Boston, Massachusetts

Clinical Instructor
Department of Biomedical, Surgical, and
Dental Sciences
University of Milan

Private Practice Milan, Italy

### Lucía Barallat, DDS, MS, PhD

Associate Professor Department of Periodontology The University Dental Clinic International University of Catalonia

Private Practice Limited to Periodontology and Implant Dentistry Barcelona, Spain

### Alvaro Blasi, DDS, CDT

Adjunct Assistant Professor Department of Restorative Sciences Dental College of Georgia Augusta University Augusta, Georgia

Private Practice Barcelona, Spain

### Gonzalo Blasi, DDS, MS

Dean's Faculty
Division of Periodontics
School of Dentistry
University of Maryland
Baltimore, Maryland

Associate Faculty
Department of Periodontics
The University Dental Clinic
International University of Catalonia

Private Practice Barcelona, Spain

### Ignacio Blasi, DDS, MS, PhD

Dean's Faculty
Division of Orthodontics
School of Dentistry
University of Maryland
Baltimore, Maryland

Private Practice Fairfax, Virginia

Private Practice Barcelona, Spain

### Miguel Romero Bustillos, DDS, PhD

Resident

Iowa Institute for Oral Health Research Department of Periodontics College of Dentistry and Dental Clinics University of Iowa Iowa City, Iowa

### Carlos Parra Carrasquer, DDS

Clinical Assistant Professor Assistant Program Director Department of Periodontics Texas A&M University College of Dentistry Dallas, Texas

### Emilio Couso-Queiruga, DDS, MS

Resident
Department of Periodontics
College of Dentistry and Dental Clinics
University of Iowa
Iowa City, Iowa



### Anusha Reddy Etikala, BDS, MS

Private Practice Limited to Periodontics and Implantos Private Practice Limited to Periodontics and Implantology
Dentistry

El Paso, Texas

Seattle, Washington

### Basel Elnayef, DDS, MS, PhD

Assistant Professor Department of Oral and Maxillofacial Surgery The University Dental Clinic International University of Catalonia

Private Practice Barcelona, Spain

### Carlos Garaicoa-Pazmiño, DDS, MS

Associate Professor Department of Periodontology School of Dentistry Oregon Health & Science University Portland, Oregon

### Alexandra Plonka Hosking, DDS, MS

Adjunct Clinical Lecturer in Dentistry Department of Periodontics and Oral Medicine School of Dentistry University of Michigan Ann Arbor, Michigan

Private Practice Limited to Periodontics and Implantology Grosse Pointe Woods, Michigan

### Theodoros Katsaros, DDS, MSD

Clinical Assistant Professor Graduate Program Director Department of Periodontics College of Dentistry and Dental Clinics University of Iowa Iowa City, Iowa

### Arash Khojasteh, DDS, MS, PhD

Chairman and Program Director
Department of Tissue Engineering and Applied Cell Sciences
Associate Professor
Department of Oral and Maxillofacial Surgery
Shahid Beheshti University of Medical Sciences
Tehran, Iran

Private Practice Limited to Periodontics and Implantology

### Guo-Hao Lin, DDS, MS

Karaj, Iran

Health Sciences Assistant Clinical Professor Department of Orofacial Sciences School of Dentistry University of California, San Francisco San Francisco, California

### Manoela Domingues Martins, DDS, PhD

Associate Professor Department of Oral Pathology School of Dentistry Federal University of Rio Grande do Sul Porto Alegre, Brazil

### Alberto Monje, DDS, MS, PhD

Assistant Lecturer
Department of Periodontology
The University Dental Clinic
International University of Catalonia
Barcelona, Spain

Adjunct Clinical Assistant Professor Department of Periodontology School of Dentistry University of Michigan Ann Arbor, Michigan

Private Practice Badajoz, Spain

### Jose Nart, DDS, PhD

Professor Chairman and Program Director Department of Periodontology The University Dental Clinic International University of Catalonia Barcelona, Spain

Vice President Spanish Society of Periodontics and Osseointegration



Resident
Department of Periodontics and Oral Medicine
School of Dentistry
University of Michigan
Ann Arbor, Michigan

### Juan C. Rodríguez, DDS, MS

Private Practice East Lansing, Michigan

Adjunct Clinical Assistant Professor Department of Periodontics and Oral Medicine School of Dentistry University of Michigan Ann Arbor, Michigan

### Rachel Sheridan Sinacola, DDS, MS

Private Practice Grand Rapids, Michigan

Adjunct Clinical Lecturer in Dentistry Department of Periodontics and Oral Medicine School of Dentistry University of Michigan Ann Arbor, Michigan

### Fernando Suárez López del Amo, DDS, MS

Private Practice Tacoma, Washington



Department of Periodontics College of Dentistry and Dental Clinics University of Iowa Iowa City, Iowa

### Lorenzo Tavelli, DDS, MS

Adjunct Clinical Assistant Professor and Research Fellow Department of Periodontics and Oral Medicine School of Dentistry University of Michigan Ann Arbor, Michigan

### Vivian Petersen Wagner, DDS, PhD

Postdoctoral Researcher Department of Oral Diagnosis Piracicaba School of Dentistry University of Campinas Campinas, Brazil

### Shan-Huey Yu, DDS, MS

Clinical Assistant Professor
Department of Periodontics and Oral Medicine
School of Dentistry
University of Michigan
Ann Arbor, Michigan

# 1



### **ANATOMY**

Miguel Romero Bustillos, DDS, PhD

he periodontium comprises the supporting structures of the dentition. It is composed of four main elements: gingiva, cementum, periodontal ligament (PDL), and bone. Understanding this dynamic network of tissues is pivotal for the proper performance of the many procedures related to periodontal therapy. This chapter describes the different structures of the periodontium from microscopic and macroscopic points of view.

The **attachment apparatus**, also known as *periodontal attachment*, is an aggregate of tissues with the main function of anchoring teeth to the alveolus. It consists of cementum, alveolar bone, PDL, and gingiva. Several terms are highly relevant with this regard and are described by the American Academy of Periodontology (AAP) *Glossary of Periodontal Terms* (see sidebar).<sup>1</sup>

### **Periodontium: Attachment Apparatus**

### **PERIODONTAL LIGAMENT**

The PDL is a specialized connective tissue located between the bony walls of the dental socket and the dental root. It surrounds the majority of the dental root and attaches the teeth to the alveolar bone. In the most coronal portion, the PDL is continued with the lamina propria of the gingiva. Characterized by its hourglass shape, this specialized connective tissue narrows at the middle part, with an average width ranging from 0.2 to 0.4 mm.<sup>3</sup> The PDL space decreases with age and increases under excessive load.

### Origin

The PDL develops in a cell population from the dental follicle. As the crown approaches the oral mucosa, fibroblasts produce collagen fibrils without organized orientation. Later, prior to tooth eruption, the fibroblasts adopt an oblique orientation adjacent to the cementum. Finally, after this fibroblast arrangement, fibers with organized orientation are developed at the cementum surface as well as at the alveolar bone proper. These fibers will continue elongating until they reach each other at the middle portion of the

### DEFINITIONS AND TERMINOLOGY

Alveolar bone proper: Compact bone that composes the alveolus (tooth socket). Also known as the *lamina dura* or *cribriform plate*, the fibers of the periodontal ligament insert into it.

**Alveolar process:** The compact and cancellous bony structure that surrounds and supports the teeth.

**Attached gingiva:** The portion of the gingiva that is firm, dense, stippled, and tightly bound to the underlying periosteum, tooth, and bone.

**Attachment apparatus:** The cementum, periodontal ligament, and alveolar bone.

**Biologic width:** The dimension of soft tissue composed of a connective tissue and epithelial attachment extending from the crest of bone to the most apical extent of the pocket or sulcus. This term was recently redefined as "supracrestal tissue attachment."<sup>2</sup>

**Bundle bone:** A type of alveolar bone, so-called because of the "bundle" pattern caused by the continuation of the principal (Sharpey) fibers into it.

Fibroblast: The predominant connective tissue cell; a flattened, irregularly branched cell with a large oval nucleus that is responsible in part for the production and remodeling of the extracellular matrix.



TABLE 1-1 Principal periodontal ligament fibers<sup>4,5</sup>

	Location	Origin	Insertion	Orientation	Function
Alveolar crest fibers	Between CEJ and alveolar bone crest	Cementum	Alveolar crest	Mostly bucco- lingual but also mesiodistal	Prevent extrusion of the teeth and resist lateral tooth movements
Horizontal fibers	Directly apical to the crest	Cementum	Alveolar bone proper	Horizontal across the PDL	Prevent lateral tooth movement
Oblique fibers	Middle two-thirds of the PDL	Cementum	Alveolar bone proper	Oblique in a coro- nal direction	Resist apically directed chewing forces
Apical fibers	Apical portion of the PDL	Apical portion of cementum	Apical portion of alveolar bone proper	Irregular fashion in horizontal or verti- cal dimension	Resist forces of luxation
Interradicular fibers	Furcation region	Interradicular cementum	Interradicular coronal portion of alveolar bone proper	Vertical and horizontal	Resist tooth tipping, torquing, and luxation
Transalveolar fibers	Primarily crestal region	Cementum	Cementum of adjacent tooth	Horizontal	Provide support and stability, prevent tooth movement

CEJ, cementoenamel junction.

Free gingiva: The part of the gingiva that surrounds the tooth and is not directly attached to the tooth surface.

**Gingival groove:** A shallow, V-shaped groove that is closely associated with the apical extent of free gingiva and runs parallel to the margin of the gingiva. The frequency of its occurrence varies widely.

**Gingival papilla:** The portion of the gingiva that occupies the interproximal spaces. The interdental extension of the gingiva.

### Hertwig epithelial root sheath

(HERS): An extension of the enamel organ (cervical loop) Determines the shape of the roots and initiates dentin formation during tooth development. Its remnants persist as epithelial rests of Malassez in the periodontal ligament.

PDL. The orientation of the fibers will be determined by the location within the PDL (Table 1-1). $^{4,5}$ 

### Composition

The PDL is formed by different cell types. The fibroblasts are the most abundant as they are responsible for the metabolism of the extracellular components. Within this heterogeneous population of fibroblasts within the PDL, osteoblast-like fibroblasts are also present, and these are rich in alkaline phosphatase. <sup>6,7</sup> In addition, the PDL contains stem cells, epithelial cell rests of Malassez, cells from the blood vessels, and cells associated with the immune and nervous systems.

The extracellular matrix of the PDL consists of collagenous and noncollagenous proteins. Collagen type I is the most abundant, and it is also the primary constituent of the Sharpey fibers, together with collagen II, V, VI, XII, and XIV.8 Other noncollagenous proteins present in the PDL are tenascin, fibronectin, vitronectin, elastin, and glycoproteins. In addition, hyaluronate, heparan sulfate, chondroitin sulfate, and dermatan sulfate are the glycosaminoglycans identified in the PDL. Dermatan sulfate is the principal glycosaminoglycan, while versican and decorin are the main proteoglycans.<sup>8,9</sup>

### **ALVEOLAR BONE**

One of the two mineralized tissues that comprises the attachment apparatus is the alveolar bone. Just like any other type of bone in the human body, it is composed of a mineralized matrix and a nonmineralized connective tissue. Within the mineralized tissues, calcium is the most prevalent mineral in the form of hydroxyapatite. The alveolar bone, also known as alveolar process, consists of spongy bone, cortical plates, and the alveolar bone proper (Table 1-2). The crest of the alveolar bone refers to the most coronal portion of it, and its distance from the cementoenamel junction (CEJ) in a healthy periodontium is within the range of 1 to 3 mm.

The alveolar bone is created following an intramembranous ossification with ectomesenchymal cells from the dental follicle intervening in the developmental process. The presence of teeth is essential for the development of the alveolar bone. As such, in absence of a PDL, the alveolar bone proper will not develop.<sup>5</sup>

The alveolar bone houses the teeth, providing protection and support and allowing proper functioning during mastication, absorbing and distributing the occlusal forces. The primary function of the alveolar bone is to provide a structure where the Sharpey fibers of the PDL anchor to keep the tooth in position and function.

The chemical composition of alveolar bone is 65% hydroxyapatite and 35% organic material such as collagen and noncollagenous proteins (eg, osteo-calcin, bone sialoprotein, phosphoprotein, osteonectin, and bone morphogenetic proteins).

Microscopically, two different types of mature bone can be observed based on the organization: (1) the lamellar bone, containing osteons which consist of a blood vessel surrounded by concentric lamellae, and (2) the **bundle bone** where PDL fibers (Sharpey fibers) anchor. In the bundle bone, lamellae can be found parallel to adjacent marrow spaces, and the disposition is parallel to the tooth surface.

### **CEMENTUM**

Cementum is the second mineralized tissue of the attachment apparatus. It is an avascular mineralized connective tissue that surrounds the dentin at the level of the dental root. Its primary function is to allow for the anchorage of Sharpey fibers that will keep the tooth in the alveolus as well as to adapt and protect during tooth wear and movement. The thickness of cementum increases with age. Also, apical portions of the dental root present with thicker cementum than the coronal counterparts. The CEJ is the anatomical area where the crown meets the root. Schroeder and Scherle described three types of relationships between cementum and enamel: edge to edge; cementum covering the enamel; or a gap between both structures where dentin is exposed. The most prevalent interrelation is cementum covering the enamel, followed by edge to edge and gap. 11

Based on the presence of cementocytes embedded in its extracellular matrix, the cementum can be classified as cellular or acellular. In addition,

Lamina propria: In the mucous membrane, the connective tissue coat just beneath the epithelium and basement membrane. In skin, this layer is known as the *dermis*.

**Mucogingival junction:** The junction of the gingiva and the alveolar mucosa.

**Osseointegration:** A direct contact, at the light microscopic level, between living bone tissue and an implant.

**Periodontal ligament (PDL):** A specialized fibrous connective tissue that surrounds and attaches roots of teeth to the alveolar bone. Also known as the *periodontal membrane*.

**Periodontium:** The tissues that invest and support the teeth, including the gingiva, alveolar mucosa, cementum, periodontal ligament, and alveolar supporting bone. Also known as the *supporting structure of the tooth*.

Rete pegs: Ridge-like projections of epithelium into the underlying stroma of connective tissue that normally occur in the mucous membrane and dermal tissue subject to functional stimulation.



**TABLE 1-2** Features of alveolar bone

	Location	Thickness	Composition	Characteristics
Alveolar bone proper	Wall of the socket	0.1 to 0.4 mm	Lamellated and bundle bone	<ul> <li>Perforated, carrying interalveolar nerves and blood vessels.</li> <li>Radiographically identified as cribriform plate or lamina dura.</li> </ul>
Spongy bone	Between alveolar bone proper and cortical plates	More volume present in maxilla at interden- tal and interradicular septa. Very limited in buccal sites followed by lingual and palate sites.	Trabeculae surrounded by marrow that contains adipocytes and pluripotent stem cells	<ul> <li>Highly vascularized. The amount and organization will determine the classification.</li> <li>Regular or irregular orientation of trabeculae can be identified based on the location.</li> </ul>
Cortical plates	Outline the alveolar process	Variable from posterior to anterior sites. Buccal thinner than lingual.	Osteons and interstitial lamellae	Poor intrinsic vascularization. Highly remodeled in the most coronal portion after tooth extraction.

**TABLE 1-3** Features of the different types of cementum

	Location	Thickness	Contain cells	Intrinsic collagen fibers	Extrinsic collagen fibers	Developed by
Acellular afibrillar cementum	Coronal part, covering enamel surface. One of the components of acellular extrinsic fiber cementum.	1 to 15 μm	No	No	No	Cementoblasts
Acellular extrinsic fiber cementum	Cervical third of the root	30 to 230 μm	No	No	Yes (composed of bundles of Sharpey fibers)	Cementoblasts and fibroblasts
Cellular mixed stratified cementum	Apical third of the root and furcation. Tip of the apex.	100 to 1,000 μm	Yes	Yes	Yes (composed of bundles of Sharpey fibers)	Cementoblasts and fibroblasts
Cellular intrinsic fiber cementum	Filling resorption lacunae of the root	Varies	Yes	Yes	No	Cementoblasts

the fibers that form the cementum will contribute to the classification of the different types<sup>5</sup> (Table 1-3).

As in the formation of the PDL, cementum starts developing in a prefunctional stage prior to the eruption of the tooth. After the crown is formed, the cells of the inner and outer enamel epithelium that constitute the cervical loop will proliferate deeper into the ectomesenchyme driving the development of the dental root. This structure

is known as the Hertwig epithelial root sheath (HERS). The most apical portion of the HERS, which encloses the dental papilla, is known as the *epithelial diaphragm*. Cells from the HERS induce the differentiation of the dental papilla cells in a coronoapical direction to become odontoblasts that will form the dentin of the root. The number and morphology of the dental roots will be determined by the disposition of the HERS. The cementum, the mineral portion of the root

facing the PDL, is formed by cementoblasts that are believed to originate from the ectomesenchymal cells of the dental follicle after the disintegration of the HERS. Cells from the HERS produce different proteins and mediators to induce the differentiation of the dental follicle cells into cementoblasts. Fibroblasts in the area produce bundles of collagen fibrils that form fringe fibers, and these are anchored to the tooth by the deposition of a mineral matrix by cementoblasts.

When the tooth is near to entering its functional stage, a shift in the formation of cementum can be seen from acellular extrinsic fibrillar cementum to mixed stratified cementum. The rate of growth of cementum is 1.5 to 3 µm per year. 12

Even though the previously described formation of cementum is the most accepted theory, an alternative hypothesis has been proposed. This theory suggests an enhanced role of the HERS in the formation of cementum through the differentiation of HERS cells to become cementoblasts.13

The chemical composition of cementum is similar to bone with approximately one-third organic material, one-third mineral phase, and one-third water. The primary inorganic structure of cementum is also hydroxyapatite crystals. The organic material is composed of collagen, glycoproteins, and proteoglycans (Box 1-1).

### **GINGIVA**

The oral mucosa is composed of the mucosal tissues that cover the mouth, and it can be classified as masticatory mucosa (gingiva and hard palate), lining mucosa (alveolar mucosa, floor of the month, and internal surface of lips), and specialized mucosa (tongue). The lining or alveolar mucosa extends inside the cheeks, floor of the mouth, as well as soft palate, and it is characterized by the presence of a basal layer (which is positive to the expression of keratin 5, 14, and 19), an intermediate layer, and a superficial layer expressing keratin 13 and 4.14

The gingiva (masticatory mucosa) is composed of free gingiva and attached gingiva, and it is characterized by the presence of keratin in the most superficial layer. Histologically, four layers of cells have been described (Fig 1-1):

- 1. Stratum basale, which is characterized by the expression of keratin 5 and 14
- 2. Stratum spinous, named due to the spinous morphology of the cells in this layer
- 3. Stratum granulosum, characterized by the presence of round cytoplasmic granules
- 4. Stratum corneum with cornified cells

Not for pul	Olicano de la companya dela companya dela companya dela companya dela companya de la companya de	ical composition of cementum
e believed	Organic chem	ical composition of cementum
he dentalesse from the nduce the	Collagenous proteins	Collagen I (90%) Collagen III (5%)
ntoblasts. fibrils that oth by the	Noncollagenous proteins	Glycoproteins Glycolipids Proteoglycans
al stage, a		Enamel-related proteins

Gingiva has different names and presents with slight morphologic differences depending on the tissue that it covers (ie, free gingiva or attached gingiva; Fig 1-2).

### Free gingiva

Free gingiva is the portion of the gingival epithelium that extends from the free gingival margin to the gingival groove (see Fig 1-2). The gingival groove is defined as the "shallow linear depression on the gingiva surface that demarcates the free gingiva and the attached gingiva."1 The free gingiva covers the teeth at the vestibular and lingual sites following the contour of the tooth and the dental papilla. In normal conditions, the free gingiva presents as a coral pink color. The location of the gingival groove is determined by the position of the CEJ, and it is present in 4% to 54% of teeth with differences based on tooth type.15,16

### Attached gingiva

Attached to the tooth and/or alveolar bone, the attached gingiva is delimited by the gingival groove at the coronal end and the mucogingival junction at the apical end. In healthy conditions, it also presents with a coral pink color. A morphologic characteristic of the attached gingiva is the stippling or orange peel appearance. The stippling corresponds to small epithelial ridges and is developed in areas of high keratinization. When the attached gingiva is inflamed, it loses the superficial stippling, and the color turns to a darker red. 15,17,18

The mucogingival junction, which is the interphase between the attached gingiva and the oral mucosa, is located between 3 to 5 mm apical to the alveolar crest, and it has been shown to be stable over the years in reference to the base of the mandible or floor of the nose. Consequently, an increase in attached gingiva with age has been associated with the continuous eruption of the dentition. 19,20 The dimensions of the attached gingiva have been investigated in classic studies by Bowers<sup>21</sup> and Voigt

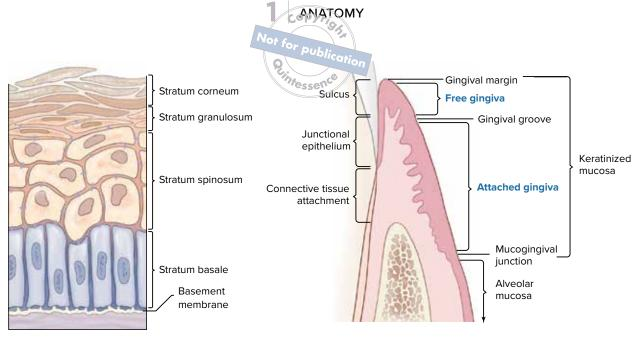

Fig 1-1 Layers of keratinized gingiva.

Fig 1-2 The gingiva.

et al.<sup>22</sup> In the maxilla, the sites with the greatest width of attached gingiva are the central and lateral incisors. There is a decrease in canines and first premolars, and a slight increase over the second premolar and molar locations. In the mandible, the incisors also present with the greatest amount of attached gingiva with a sharp decrease around the canines and first premolars. At the second premolar site, the attached gingiva increases, and a decrease at the mandibular molar area is also observed. On the lingual aspect, the molar area presents with the greatest attached gingiva followed by premolars, incisors, and canines.

Based on the location and microscopic appearance, the gingival epithelium can be classified into three types: oral, sulcular, and junctional epithelium.

### **Oral epithelium**

The oral epithelium is a keratinized stratified squamous epithelium that extends from the mucogingival junction to the free gingival margin. In some areas of the most superficial layer, the stratum corneum, the cells maintain their nuclei and are considered parakeratinized. If no nuclei are present in the stratum corneum, this epithelium is considered orthokeratinized. In addition to the keratinocytes, other cells can be found in the oral epithelium, such as melanocytes, which give pigmentation to the epithelium; Langerhans cells, which play a role in the

immune response; and Merkel cells, which are important for sensory function.

### Sulcular epithelium

This is the epithelial tissue located in the sulcus, and it extends from the free gingival margin to the most coronal portion of the junctional epithelium. It is a nonkeratinized stratified squamous epithelium.

### Junctional epithelium

The junctional epithelium extends apically from the base of the gingival sulcus following the tooth structure, and it is a nondifferentiated stratified squamous epithelium.<sup>23</sup> In healthy situations with no history of periodontal disease or gingival deformities, the deepest portion of the junctional epithelium is located around the CEJ. It has a triangular shape with the base at the bottom of the sulcus and a vertex located apically. The base of the junctional epithelium has a layer 20 to 30 cells thick, which decreases in number to become a bilayer at the level of the CEJ.<sup>24</sup> The junctional epithelium is attached to the tooth surface through hemidesmosomes, while the connections in between the epithelial cells are established by desmosomes, adherents, gaps, and tight junctions.<sup>25</sup>

The gingival epithelial tissue lies over connective tissue establishing finger-type indentations of epithelial tissue

### Periodontium: Attachment Apparatus

TABLE 1-4 Main connective tissue fibers<sup>5,28</sup>

	Subclassification	Origin	Direction
Dentogingival fibers	Subgroup A	Cementum	Free gingiva
	Subgroup B	Cementum	Attached gingiva
	Subgroup C	Sweep down and across the crest	NA
Alveologingival fibers	NA	Periosteum	Free gingiva and attached gingiva
Circular fibers	NA	Encircle each tooth within the co	nnective tissue
Dentoperiosteal fibers	NA	Cementum apical to the dento- gingival fibers	Crest of the alveolar bone. Some fibers may insert into muscles of the vestibule.
Transseptal fibers	NA	Cementum	Cementum of adjacent tooth

NA, not applicable.

termed ridges. This connective tissue subjacent to the epithelium of the attached gingiva is known as lamina **propria**. The lamina propria is a highly vascularized tissue with two known portions: the papillary layer, which is the most superficial, and the reticular layer. In the papillary layer, the interphase between the connective tissue of the lamina propria and the epithelium follow a wavy morphology with projections of connective tissue called papillae and epithelial ridges known as rete pegs. The interface between the sulcular epithelium, the junctional epithelium, and the connective tissue is characterized by the absence of rete pegs. The lamina propria consists of 57% to 60% connective tissue fibers/fibrous proteins, 5% to 8% cells, and 35% other components such as blood vessels, nerves, and ground substance of the intercellular matrix.5,26

The main cell type in the lamina propria is the **fibroblast**, which is the main cell responsible for the formation and remodeling of the connective tissue. The main fibers of the lamina propria are comprised by collagen type I, III, IV, and V, with minor presence of elastic fibers and oxytalan fibers. The fibers in the gingiva follow a specific orientation and are classified into different bundles. The main connective tissue fibers are dentogingival, alveologingival,

circular, dentoperiosteal, and transseptal (Table 1-4 and Figs 1-3 and 1-4).<sup>5,27,28</sup> In addition, secondary connective tissue fibers are periosteogingival, interpapillary, transgingival, intercircular, semicircular, and intergingival.<sup>29</sup> The main as well as the secondary fibers are part of the connective tissue attachment.

The interface between the connective tissue and the epithelium is a specialized form of extracellular matrix named the *basement membrane* or *basal membrane*. The basal membrane consists of a highly crosslinked matrix of collagen and glycoproteins such as laminin, perlecan, and entactin, and it is composed of several layers. Under electron microscopy, three components can be differentiated: the lamina lucida, the lamina densa, and the lamina reticularis.<sup>27</sup>

The interdental gingiva or papilla refers to the soft tissue that occupies the space between the teeth and consists of an epithelium with a subjacent dense connective tissue. The shape of this interdental gingiva is determined by the morphology of the teeth and the CEJ. In anterior sites, it presents with a pyramidal shape, whereas in posterior sites, it presents with a concave shape. The epithelium that covers this concave portion is known as the *col epithelium*.<sup>28,30</sup>

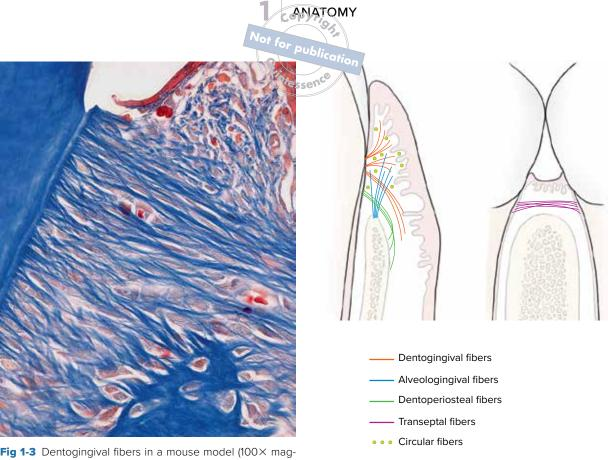

Fig 1-3 Dentogingival fibers in a mouse model (100× magnification).

Fig 1-4 Gingival fibers.

**TABLE 1-5** Classic studies on the dimensions of supracrestal tissue attachment and sulcus

	Sulcular epithelium (mm)	Junctional epithelium (mm)	Connective tissue (mm)
Gargiulo et al <sup>32</sup>	0.69	0.97	1.07
Vacek et al <sup>33</sup>	1.34	1.14	0.77

### SUPRACRESTAL TISSUE ATTACHMENT

The junctional epithelium and connective tissue attachment together are known as the supracrestal attached tissues (formerly referred to as **biologic width**).<sup>2,31</sup> The dimensions of these structures were investigated by Gargiulo et al<sup>32</sup> and Vacek et al<sup>33</sup> in human cadavers reporting an average distance of 2.04 mm and 1.91 mm, respectively (Table 1-5).

A meta-analysis by Schmidt et al<sup>34</sup> in 2013 concluded that the biologic width ranges from 2.15 mm to 2.30 mm, with posterior teeth having longer junctional epithelium and the dimension of connective tissue attachment being larger in buccal and lingual surfaces compared with interproximal sites.34



## Peri-Implant Attachment Apparatus

The replacement and restoration of the missing dentition by means of dental implants has become a routine procedure in daily practice. As such, a plethora of systems with different macro- and microstructures are available on the market. However, independently of the design, the proper functioning of dental implants is primarily based on the process of **osseointegration**. This phenomenon is defined as the direct contact between the surface of a loaded implant and vital bone.

Considerable differences exist between the structures giving support to dental implants and natural dentition, the most important being the lack of PDL for osseointegrated implants. However, at the most coronal portion, some similarities can be found. Similar to the supracrestal attached tissues in the natural dentition, implants also present in their most coronal portion with a sulcus epithelium, junctional epithelium, and connective tissue.35 In 1991 in an animal model, Berglundh et al35 described the differences in the arrangement of collagenous fibers in the connective tissue between teeth and implants. Essentially, while the collagenous fibers run perpendicular to the axis of the tooth, they run parallel to the surface of an implant. The composition of the connective tissue also seems to differ between implants and teeth. As such, more collagen and fewer cells have been found around dental implants in comparison with teeth.<sup>35</sup> Moon et al<sup>36</sup> also described that although generally a reduced number of cells have been found in the periimplant tissue, a cell-rich zone is present in the connective tissue adjacent to the implant-abutment surface with high concentration of fibroblasts.

The absence of PDL space around dental implants also determines the lack of vascularization from this structure. Consequently, the blood vessels that irrigate the perimplant mucosa are terminal branches from the periosteum. On the other hand, both natural dentition and dental implants present with a vascular plexus adjacent to the junctional epithelium.<sup>37</sup>

- American Academy of Periodontology. Glossary of Periodontal Terms. American Academy of Periodontology, 2001.
- Jepsen S, Caton JG, Albandar JM, et al. Periodontal manifestations of systemic diseases and developmental and acquired conditions: Consensus report of workgroup 3 of the 2017 World Workshop on the Classification of Periodontal and Peri-Implant Diseases and Conditions. J Periodontol 2018;89(suppl 1):S237

  S248.
- Nanci A, Bosshardt DD. Structure of periodontal tissues in health and disease. Periodontol 2000 2006;40:11–28.
- 4. Sicher H. The principal fibers of the periodontal membrane. Bur 1954;55:2–6.
- Schroeder HE. Handbook of Microscopic Anatomy. Vol 5: The Periodontium. Berlin: Springer-Verlag, 1986.
- Cho MI, Garant PR. Development and general structure of the periodontium. Periodontol 2000 2000;24:9–27.
- Goseki T, Shimizu N, Iwasawa T, Takiguchi H, Abiko Y. Effects of in vitro cellular aging on alkaline phosphatase, cathepsin activities and collagen secretion of human periodontal ligament derived cells. Mech Ageing Dev 1996;91:171–183.
- 8. Narayanan AS, Page RC. Connective tissues of the periodontium: A summary of current work. Coll Relat Res 1983;3:33–64.
- Bartold PM. Connective tissues of the periodontium. Research and clinical implications. Aust Dent J 1991;36:255–268.
- Schroeder HE, Scherle WF. Cemento-enamel junction: Revisited. J Periodontal Res 1988:23:53–59.
- Neuvald L, Consolaro A. Cementoenamel junction: Microscopic analysis and external cervical resorption. J Endod 2000;26:503– 508.
- 12. Bosshardt DD, Selvig KA. Dental cementum: The dynamic tissue covering of the root. Periodontol 2000 1997;13:41–75.
- Foster BL, Popowics TE, Fong HK, Somerman MJ. Advances in defining regulators of cementum development and periodontal regeneration. Curr Top Devl Biol 2007;78:47–126.
- Presland RB, Dale BA. Epithelial structural proteins of the skin and oral cavity: Function in health and disease. Crit Rev Oral Biol Med 2000;11:383–408.
- Ainamo J, Löe H. Anatomical characteristics of gingiva. A clinical and microscopic study of the free and attached gingiva. J Periodontol 1966;37:5–13.
- Shirmohammadi A, Faramarzie M, Lafzi A. A clinical evaluation of anatomic features of gingiva in dental students in Tabriz, Iran. J Dent Res Dent Clin Dent Prospects 2008;2:90–94.
- Orban B. Clinical and histologic study of the surface characteristics of the gingiva. Oral Surg Oral Med Oral Pathol 1948;1:827– 841.
- Kyllar M, Witter K, Tichy F. Gingival stippling in dogs: Clinical and structural characteristics. Res Vet Sci 2010;88:195–202.
- Ainamo A. Influence of age on the location of the maxillary mucogingival junction. J Periodontol Res 1978;13:189–193.
- Ainamo A. Optimal reference line for determination of the location of the maxillary mucogingival junction in the orthopantomogram. Proc Finn Dent Soc 1977;73:70–75.
- Bowers GM. A study of the width of the attached gingiva. J Periodontol 1963;34:201–209.
- Voigt JP, Goran ML, Flesher RM. The width of lingual mandibular attached gingiva. J Periodontol 1978;49:77–80.
- Hormia M, Owaribe K, Virtanen I. The dento-epithelial junction: Cell adhesion by type I hemidesmosomes in the absence of a true basal lamina. J Periodontol 2001;72:788–797.



- 24. Bartold PM, Walsh LJ, Narayanan AS. Molecular and cell Liplogy of the gingiva. Periodontol 2000 2000;24:28–55.
- Shimono M, Sugira K, Yamamura T. Intercellular junctions of note mal human gingival epithelium. A study using freeze-fracture. Bull Tokyo Dent Coll 1981;22:223–236.
- Lang NP, Lindhe J. Clinical Periodontology and Implant Dentistry, ed 6. Ames, IA: Wiley Blackwell, 2015.
- Kobayashi K, Rose GG, Mahan CJ. Ultrastructure of the dentoepithelial junction. J Periodontal Res 1976;11:313–330.
- Schroeder HE, Listgarten MA. The gingival tissues: The architecture of periodontal protection. Periodontol 2000 1997;13:91–120.
- Page RC, Ammons WF, Schectman LR, Dillingham LA. Collagen fibre bundles of the normal marginal gingiva in the marmoset. Arch Oral Biol 1974;19:1039–1043.
- 30. Cohen B. Pathology of the interdental tissues. Dent Pract 1959;9:167–173.
- Cohen DW. Pathogenesis of Periodontal Disease and Its Treatment. Washington, DC: Walter Reed Army Medical Center, 1962.
- Gargiulo AW, Wentz FM, Orban B. Dimensions and relations of the dentogingival junction in humans. J Periodontol 1961;32:261– 267.

- which sets JS, Gher ME, Assad DA, Richardson AC, Giambarresi LI. The dimensions of the human dentogingival junction. Int J Periodontics Restorative Dent 1994;14:154–165.
- Schmidt JC, Sahrmann P, Weiger R, Schmidlin PR, Walter C. Biologic width dimensions: A systematic review. J Clin Periodontol 2013;40:493–504.
- Berglundh T, Lindhe J, Ericsson I, Marinello CP, Liljenberg B, Thomsen P. The soft tissue barrier at implants and teeth. Clin Oral Implants Res 1991;2:81–90.
- Moon IS, Berglundh T, Abrahamsson I, Linder E, Lindhe J. The barrier between the keratinized mucosa and the dental implant. An experimental study in the dog. J Clin Periodontol 1999;26:658– 663
- Berglundh T, Lindhe J, Jonsson K, Ericsson I. The topography of the vascular systems in the periodontal and peri-implant tissues in the dog. J Clin Periodontol 1994;21:189–193.



### **INDEX**

Page numbers followed by "t" denote tables; those followed by "f" denote figures; and those followed by "b" denote boxes.

A	Age	radiographic examination of, 17
ABCDE system, 305, 305f	attached gingiva increases caused by, 5	Alveolar bone proper
Abfraction, 67, 73	gingival recession prevalence associated	clinical features of, 3, 4t
Abrasion, 67	with, 254	crestal, 17
Abscess	as risk determinant, 39	definition of, 1, 173
antibiotics for, 325	tooth mortality and, 79	Alveolar crest
	Aggregatibacter actinomycetemcomitans, 28,	fibers of, 2t
periodontal, 20b	36, 100, 148	implant position relative to, 199-200
postprophylaxis, 104	Aggressive periodontitis	Alveolar mucosa, 5, 14f
Absorbable barrier membranes, 121t, 122,	chronic periodontitis and, comparison	Alveolar osteitis, 319
125–126, 177f, 223–224, 224b	between, 32	Alveolar process
Absorbable collagen sponge, 235	classification of, 20b	anatomy of, 3
Abutment	definition of, 24	definition of, 1, 173
connections, 197, 197t	description of, 31	formation of, 173
definition of, 181	genetics in, 39	Alveolar ridge defects
properties of, 195	illustration of, 32f	classification of, 232
Accessory canals, 54–55, 55f	metronidazole and amoxicillin for, 149t	horizontal augmentation for. See
Acellular cementum, 3, 4t	pathogens that cause, 28	Horizontal bone augmentation.
Acellular dermal matrix, 122	prevalence of, 26	vertical augmentation for. See Vertical
Acetaminophen, 328–329	systemic antibiotics for, 146	bone augmentation.
Acquired immunodeficiency diseases, 32	Air polishing, 100, 217t	Alveolar ridge deficiency
ACS. See Absorbable collagen sponge.	Airway obstruction, 344	classifications of, 220–222, 221f–222f
Actinic cheilitis, 335	Till way obstruction, 544	illustration of, 224f
Actinomyces, 26, 27f	Alcohol, 40	Alveolar ridge preservation
Actisite, 150t, 150–151	Alendronate, 152	anatomical characteristics of, 173–174,
Active eruption, 276, 280	Allergic reactions, 340–341	174f
Acyclovir, 335	Allergy, 337	goals of, 177
Adeno-associated virus, 135, 135t	Allografts	after tooth extraction. See Tooth
Adenomatoid odontogenic tumor, 315t	demineralized freeze-dried bone, 124,	extraction.
Adenovirus, 135, 135t	235, 247	Alveologingival fibers, 7, 7t
Adipose stromal cells, in periodontal tissue	description of, 122–124, 123t	Alveolus, 174
engineering, 134t	horizontal ridge augmentation uses of,	Amalgam tattoo, 304, 304f
Adipose tissue, 39	227t	Ameloblastic carcinoma, 312
Adipose-derived stem cells, 235	sinus augmentation uses of, 247	Ameloblastic fibroma, 315t
Adjunctive treatments. See also Antibiotics.	vertical ridge augmentation uses of, 235	Ameloblastoma
azithromycin, 146, 147t	Alloplasts	characteristics of, 312–313, 313f
chemotherapeutics. See	description of, 123t, 124, 227t	unicystic, 313–314, 314f
Chemotherapeutics.	sinus augmentation uses of, 247	American Academy of Periodontology, 17,
definition of, 144	Alprazolam, 332	19, 49t, 74, 108, 144, 167
nonsurgical, 86	Altered passive eruption, 280–281, 281f	American Joint Committee on Cancer, 310
peri-implantitis treated with, 217t		
for scaling and root planing, 150	Alveolar bone	American Society of Anesthesiologists
ADM. See Acellular dermal matrix.	anatomy of, 3, 174	fasting guidelines from, 331t
Adrenal insufficiency, 339	function of, 3	Physical Status Classification System, 324, 325t
Adrenaline, 340–341	osteoporosis-related loss of, 39	Amoxicillin
Advanced glycation end products, 38	overhanging restorations' effect on, 58	AMOACHIII

	Atridox, 150t Atrophy, 231 Attached gingiva	
dosing of, 327t	Atridox, 150t 2	Basement membrane, 7
metronidazole and, 148, 149t, 326t	Atrophy, 231	Benign neoplasms, 307t, 308, 309t
Anaphylactic shock, 337, 340	Attached gingiva	Benzodiazepines, 331-332, 340
Anaphylaxis, 340-341	anatomy of, 14f	BIC. See Bone-to-implant contact.
Anesthesia	clinical examination of, 14	Biofilm
definition of, 324	definition of, 1	abscess caused by, 104
general, 330	description of, 5–6, 6f	antibiotics for, 100
local, 334	Attachment apparatus	bacteria in, 26, 27f
Angina pectoris, 337, 343	alveolar bone, 2, 3t	calculus mineralization of, 43
Angilor hope defects, 162	cementum, 2–4, 3t definition of, 1	definition of, 43
Angular bone defects, 162 Angular cheilitis, 301t	gingiva. See Gingiva.	formation of, 144 gingivitis induced by, 28–29
Antibiotics. See also Antimicrobial therapy;	peri-implant, 9	periodontitis caused by, 269
specific drug.	periodontal ligament, 1–2	pocket formation caused by, 55
abscess treated with, 325	Attrition, 67	Biologic width, 1, 8, 201, 202t, 284. <i>See also</i>
adjunctive use of, 325, 326t	Autogenous bone, 225	Supracrestal tissue attachment.
administration of, 145–146	Autogenous grafts	Biologics, 124
applications of, 100	buccal shelf donor site for, 234f	Biomarkers, periodontitis, 19
azithromycin, 146, 147t, 326t	deproteinized bovine bone mineral with,	Biomet 3i implants, 189
bactericidal, 324	234	Biomimetic implantable materials, 132
bacteriostatic, 324	description of, 122-123, 123t	Biopsy, 307-308, 308f
candidates for, 145	donor sites for, 233-234, 261	Biphasic calcium phosphate, 247
combination therapy, 148, 152	extraoral donor sites for, 233	Bisphosphonates
definition of, 324	horizontal ridge augmentation uses of,	description of, 152
indications for, 145, 325	225, 227, 227t	medication-related osteonecrosis of the
infection treated with, 325	intraoral donor sites for, 233–234	jaw caused by, 320, 320f
mechanism of action, 324	lateral ramus donor site for, 233, 233f	Bite splint, 75
metronidazole. See Metronidazole.	mandibular symphysis bone donor site for, 233–234	Blastomycosis, 301
peri-implant mucositis treated with, 215t	_	Bleeding disorders, 342
premedication regimens for, 327t prophylactic uses of, 325, 327	sinus augmentation uses of, 246–247, 248t soft tissue, 261f, 261–262	Bleeding on probing description of, 15, 15t
after scaling and root planing, 145–146	vertical bone augmentation uses of, 232–	in diabetics, 38
selection of, 327	234, 233f–234f	full-mouth, 269
tetracycline, 148–149, 326t	xenografts and, 247	illustration of, 271f
types of, 326t	Autoimmune diseases, 302f–303f, 302–303	in periodontal risk assessment, 269, 271,
Anticoagulants, 334–335	Azithromycin, 146, 147t, 326t	271f
Anti-inflammatory medications and	Azithromycin gel, 150	periodontitis and, 40
therapies, 152, 327-328	, 0	in smokers, 36–37
Antimicrobial therapy. See also Antibiotics;	В	Block graft
specific drug.	Bacteria. See also specific bacteria.	autogenous, 233
azithromycin gel, 150	clusters of, 26, 27f	definition of, 231
benefits of, 144	colonization of, 27f	horizontal bone augmentation uses of,
definition of, 144	in dental biofilm, 26, 27f	227–228, 228f
delivery of, 149	as periodontal disease risk factor, 38	onlay, 236, 236f
doxycycline, 150	spatiotemporal model of, 27f	Blood loss, during periodontal surgery, 169
local, 149–151	Bactericide, 324	BMP. See Bone morphogenetic proteins.
metronidazole gel, 151 minocycline microspheres, 149, 150	Bacteriostatic, 324	Bone augmentation. See Horizontal bone augmentation; Vertical bone
minocycline ointment, 149	Bacteroides melaninogenicus, 28 Barrier membranes	augmentation.
peri-implant mucositis treated with, 215t	absorbable, 121t, 122, 125–126, 177f,	Bone dehiscence, 277f
tetracycline fiber, 150–151	223–224, 224b	Bone fill, 118
Antiseptic, 144	composition of, 120	Bone grafts
Antiviral agents, 335	expanded polytetrafluoroethylene, 121,	allografts, 123t, 123–124, 227t
Antrum of Highmore, 242	136	alloplasts, 123t, 124, 227t
Apical fibers, 2t	exposure of, 127–128	autografts. See Autogenous grafts.
Apically positioned flap, 113, 115, 162, 282f	guided bone regeneration, 223-225, 224b,	enamel matrix derivative and, 138f
Apicocoronal position, of implant, 189-190,	224f-226f	guided bone regeneration use of, 223, 225,
272	illustration of, 120f	227, 227t
Apixaban, 335	nonabsorbable, 121t, 121-122, 125-126,	as scaffolds, 140
Arestin, 150t	177f, 223–225, 224b, 226f	xenografts, 123t, 124, 227t
Arizona studies, 113, 113t	platelet-rich fibrin as, 235	Bone lesions
ASA. See American Society of	role of, 120	central giant cell granuloma, 321, 321f
Anesthesiologists.	sinus augmentation use of, 248	fibroosseous lesions, 319, 319t
Aspirin, 335	Basal bone, 173	medication-related osteonecrosis of the
Asthma, 339–340	Basal membrane, 7	jaw, 320, 320f
Astringent, 337	Baseline data, 86	osteomyelitis, 319–320

	Cementicles, 23, 55	
osteonecrosis of the jaws, 320f, 320-321	Cementicles, 43, 55	Cigarette smoking. See Smoking.
Bone loss	Cementoblasts, 134t Cementocytes, 3	Ciprofloxacin, 326t
indices for assessing, 25b	Cementocytes, 3	Circular fibers, 7, 7t
marginal. See Marginal bone loss.	Cementoenamel junction	Clindamycin, 326t-327t
in periodontal risk assessment, 269	assessment of, 281f	Clinical attachment level
radiographic, 269	clinical attachment level and, 11, 13	barrier membrane exposure and, 127
split- versus full-thickness flap effects on,	description of, 3, 5, 7	description of, 11, 13, 14f
161	implant shoulder to, 189	intrabony defects and, 122
vertical, 16	surgical crown lengthening use of, 281	in smokers, 36-37, 111
Bone marrow mesenchymal stem cells, 134	Cementoosseous dysplasia, 319t	supportive periodontal therapy effects
Bone marrow stromal cells, 134t	Cementum	on, 268
Bone morphogenetic proteins	acellular, 3, 4t	T scores and, 39
description of, 123-124, 136t, 137	calculus attachment to, 44, 45b	Clinical attachment loss
vertical ridge augmentation uses of, 235	cellular, 3, 4t	age and, 39
Bone regeneration	chemical composition of, 5, 5b	description of, 17
guided. See Guided bone regeneration.	contaminated, 99	sex and, 39
principles of, 222	development of, 4	smoking and, 111
Bone remodeling, 194, 210f	enamel and, 3	Clinical examination
Bone resorption, 201	features of, 3–5	attached gingiva, 14
Bone tumors, 313b	function of, 3	bleeding on probing, 15, 15t
Bone-sparing agents, 152	Centers for Disease Control and Prevention,	clinical attachment level, 11, 13, 14f
Bone-to-implant contact, 183	37	furcation involvement, 11, 15-16, 16f
BOP. See Bleeding on probing.	Central giant cell granuloma, 321, 321f	keratinized gingiva, 14, 15b
Brånemark system, 184	Cervical enamel projections, 45, 45b, 45f. See	mobility, 16–17
Bronchial asthma, 339	also Enamel projections.	overview of, 11
Bruxism	Cervical wear, 263	probing depth, 11-13, 12b, 13t
definition of, 67	Chamfer margin, 283, 283f	Clinical record, 86
nocturnal, 72	Chemoprevention, 307	Clopidogrel, 335
periodontal changes caused by, 72	Chemotaxis, 132	Clotrimazole, 335
Buccal plate augmentation, 178	Chemotherapeutics, periodontal	Coagulation disorders, 335
Buccolingual position, of implant, 190	anti-inflammatory therapies, 152	Cohort studies, 290t
Bundle bone	antimicrobials. See Antimicrobial therapy.	Col epithelium, 7
definition of, 1, 3, 174	applications of, 144	Collagen
resorption of, 174	bone-sparing agents, 152	membranes, 122
Burns, 306t	definition of, 144	in periodontal ligament, 2
	flowchart for, 145f	Combination therapy, 148, 152
C	host-modulating agents, 151-152	Complex odontomas, 314, 314f
CAL. See Clinical attachment level.	matrix metalloproteinase inhibitors,	Compliance
Calcifying epithelial odontogenic tumor, 315t	151–152	definition of, 266
Calculus	nonsteroidal anti-inflammatory drugs, 152	disease progression based on level of, 267,
attachment mechanisms of, 44, 45b	oral complications of, 321, 322t	267t
biofilm mineralization into, 43	systemic antibiotics. See also Antibiotics.	Compound odontomas, 314
definition of, 26, 43	administration of, 145-146	Computer-assisted/automated probes, 12
subgingival, 26, 43, 44t, 101f	applications of, 100	Computer-based designed and fabricated
supragingival, 26, 43, 44t, 101f	azithromycin, 146, 147t	scaffolds, 140-141
Cancer, oropharyngeal, 299. See also	candidates for, 145	Computer-guided implant surgery, 187
Squamous cell carcinoma.	combination therapy, 148, 152	Concomitant endodontic-periodontal
Candida albicans, 300	indications for, 145	lesions, 285
Candidiasis, oral, 300b, 300t, 300-301, 335	metronidazole, 146, 148	Cone beam computed tomography, 17, 141
Capnocytophaga, 26, 27f	after scaling and root planing, 145-146	Connective tissue
Carcinogens, 308	tetracycline, 148-149	gingiva, 6–7, 9
Carcinoma cuniculatum, 309	Chest pain, 343	in implants versus natural dentition, 9
Cardiac arrest, 343-344, 344t	Chi-square test, 293	Connective tissue graft
Cardiopulmonary resuscitation, 337, 341,	Chlorhexidine, 101	coronally advanced flap versus, 165f
343, 344t	Choking, 344	creeping attachment, 165, 165f, 260
Carotid sinus syndrome, 338	Chronic periodontitis. See also Periodontitis.	description of, 137, 139
Case reports, 290t	aggressive periodontitis and, comparison	gingival recession treated with, 258f
Case-control studies, 290t	between, 32	healing of, 165, 165f
CBCT. See Cone beam computed	classification of, 20b	palatal donor site for, 261
tomography.	clinical features of, 30f	Conscious sedation, 330t
CEJ. See Cementoenamel junction.	definition of, 24	Consciousness, loss of, 338-339
Cell-based tissue engineering, 133, 134t,	etiology of, 29-30	Constant-pressure probes, 12
134–135	metronidazole and amoxicillin for, 149t	Contingency table, 289, 289t
Cellular cementum, 3, 4t	moderate to severe, 88f	Controlled repopulation, 118
Cellular intrinsic fiber cementum, 4t	photodynamic therapy for, 100	Coronal scaling, 110, 111t
Cellular mixed stratified cementum, 4t	C/I ratio. See Crown-to-implant ratio.	Coronally advanced flap, 137, 161, 165f, 263
Cemental tears, 43, 55–56	Cicatricial pemphigoid, 303	Coronary thrombosis, 343

	Diffusion hypoxa, 333	
Cortical autogenous tenting, 237	Diffusion hypora, 333	definition of, 288
Cortical bone blocks, 223	Distraction osteogenesis complications of, 238 definition of, 231	frequency distribution, 289
Cortical plates, 4t	complications of, 238	study protocol for, 288
Corticosteroids, 329–330	*	Examination
Coumadin. See Warfarin.	vertical ridge augmentation uses of, 238	advanced, 19
Cowden syndrome, 322t	DNA-DNA hybridization techniques, 26, 36	clinical. See Clinical examination.
CPITN probe, 12b	Down syndrome, 322t	Excessive occlusal force, 68
CPR. See Cardiopulmonary resuscitation.	Doxycycline, 148, 150, 326t	Excisional biopsy, 308, 308f
Creeping attachment	Drugs. See also Antibiotics; Antimicrobial	Excisional new attachment procedure, 108
connective tissue graft, 165, 165f, 260	therapy; specific drug.	Exostoses
definition of, 254	definition of, 324	definition of, 44
free gingival graft, 164–165, 165f, 259–260	gingival lesions caused by, 296, 296b, 296f	description of, 294, 295f
Crestal lamina dura, 17, 40 Cribriform plate. See Alveolar bone proper.	Dry socket, 319	palatal, 56, 56t Expanded polytetrafluoroethylene, 121, 136
Critical probing depth, 114	E	Experimental studies, 289
Cross-sectional studies, 290t	Early healing index, 166, 166f, 168, 168t	Extracellular matrix, of periodontal ligament,
Crowding, 44, 59, 271	Early-onset periodontitis. See Aggressive	2
Crown-lengthening surgery, 90f	periodontitis.	Extractions. See Tooth extraction.
Crown-to-implant ratio, 184, 185t	EBV. See Epstein-Barr virus.	
Crown-to-root ratio, 282–283	Ecological plaque hypothesis, 28	F
CTG. See Connective tissue graft.	Ectomesenchyme, 4	Facial bone, 176
Curettage, 107	EHI. See Early healing index.	Fainting. See Vasovagal syncope.
Curettes, 99, 215t	Ehlers-Danlos syndromes, 322t	False negative, 288–289
Cyclooxygenase 1, 152, 328	Electric toothbrush, 98	False positive, 289
Cyclooxygenase 2, 152, 328	EMD. See Enamel matrix derivative.	Fasting, 331, 331t
Cyst. See also Odontogenic cysts.	Emdogain, 138	FDBA. See Freeze-dried bone allografts.
definition of, 294	Emergencies. See Medical emergencies.	Feather-edge margin, 283, 283f
dentigerous, 316-317, 317f	Emergency kit, 344, 345t	Fentanyl, 333
eruption, 316–317	Enamel	Ferrule effect, 281
gingival cyst of adult, 316, 316f, 317t	anatomy of, 45	Fibrin clot, 162
lateral periodontal, 316, 316f, 317t	cementum and, 3	Fibroblast(s)
nasopalatine duct, 318-319, 319f	Enamel matrix derivative, 124, 136t, 138,	definition of, 1
periapical, 315, 316f	138f, 165, 262	in lamina propria, 7
radicular, 318–319	Enamel organ epithelium, 312	in periodontal ligament, 1–2
D	Enamel pearls	Fibroblast growth factor, 132, 136t, 137
	characteristics of, 47	Fibroma
Dabigatran, 335	classification of, 47t	characteristics of, 309t
DBBM. See Deproteinized bovine bone mineral.	definition of, 44, 47 formation of, 47	giant cell, 297, 299 ossifying, 319t
Decorin, 2	intradermal, 47	peripheral ossifying, 297, 297f–298t, 297t
Demineralized freeze-dried bone allografts,	Enamel projections	Fibroosseous lesions, 319, 319t
124, 235, 247	definition of, 44	Fibrous dysplasia, 319t
Denmark studies, 115, 115t	grading system for, 45b	Fistula, oral, 315
Denosumab, 320–321	prevalence of, 46t	Fixation screws, 231, 236
Dental biofilm. See Biofilm.	Enamelomas, 47	Flaps
Dental follicle cells, 134t	Endodontic lesions, 285	apically positioned, 113, 115, 162, 282f
Dental implants. See Implant(s).	Endodontic therapy, 87, 90	coronally advanced, 137, 161, 165f, 263
Dental materials, periodontium affected by,	Endodontic-periodontal relationship, 55	Friedman, 107t
56–57	Epidemiology, 24	Frisch, 107t
Dentigerous cysts, 316-317, 317f	Epilepsy, 341	full-thickness, 161-162
Dentogingival fibers, 7, 7t	Epileptic seizures, 341	healing of, 159, 161–162
Dentoperiosteal fibers, 7, 7t, 8f	Epithelial cell rests of Malassez, 312	Kirkland, 107t
Denture-related stomatitis, 301t, 335	Epithelial diaphragm, 4	microsurgical approach effects on, 168
Deproteinized bovine bone mineral, 234, 237	Epstein-Barr virus, 311	Neumann, 107t
Dermatan sulfate, 2	ePTFE. See Expanded	pedicle, 161
Dermis, 3	polytetrafluoroethylene.	split-thickness, 161t, 161–162
Desquamative gingivitis, 294, 302, 302f	Erosion, 67	Widman. See Widman flap.
Developmental disorders, 294	Eruption cysts, 316–317	Fluore avia along 326t
Dexamethasone, 329	Er:YAG laser, 100	Fluoroquinolones, 326t
DFDBA. See Demineralized freeze-dried	Esthetic crown lengthening, 280–281	Focal fibrous hyperplasia, 297, 297f–298f,
bone allografts.	European Federation of Periodontology, 19 Evidence, levels of, 289, 290t	298t Food impaction, 284–285
Diabetes mellitus description of, 37–38, 38t, 269	Evidence, levels 61, 289, 2900 Evidence-based dentistry	Forced eruption, 278, 279f
hypoglycemic coma associated with, 339	meta-analysis, 288, 289, 290t–291t,	Foreign body aspiration, 344
Diagnostic prognosis, 79	292–293	Forest plot, 292, 292t
Diazepam, 331–332	systematic reviews, 288–289, 290t–291t	Free gingiva
Diffuse large B-cell lymphoma, 311	Evidence-based practice	anatomy of, 14f
0 , 1 ,	•	•

	Giant cell fib ma, 297, 227	
definition of, 2	Giant cell fib. ma, 297, 2	wound healing after, 159, 160f
description of, 5, 6f	Gingiva	Gingivitis
Free gingival graft	amalgam tattoo or, 304, 304f	definition of, 24
complications of, 169	anatomy of, 5, 13f	dental biofilm-induced, 28–29
creeping attachment of, 164–165, 165f,	appearance of, 93	desquamative, 294, 302, 302f
259–260	attached. See Attached gingiva.	necrotizing ulcerative. See Necrotizing
epithelialization of, 163, 167f	connective tissue of, 6–7, 9	ulcerative gingivitis.
harvesting of, 166f, 167b	drug-induced enlargement of, 29, 296,	plaque-induced, 28-29, 266
healing of, 163t, 163–165	296b, 296f	plasma cell, 297
illustration of, 164f, 258f, 261f	epithelial tissue of, 6–8, 8t esthetics of, 279, 279f	prevalence of, 25 Glickman's concept, 68, 68f
pain after, 167b palatal donor site for, 166f	fibers of, 7, 7t, 8f	Glycosaminoglycans, 2
palatal wound healing after, 167	free. See Free gingiva.	Goldman-Fox probe, 12b
primary contraction of, 164	health of, 21b	Graft
secondary contraction of, 164	hyperplasia of, 296, 296b, 296f	bone. See Bone grafts.
smoking effects on, 262	inflammation of, traumatic occlusal forces	connective tissue. See Connective tissue
Free gingival margin, implant shoulder to,	on, 68	graft.
189	interdental, 7	definition of, 118
Freeze-dried bone allografts, 124, 235, 247	keratinized. See Keratinized gingiva.	free gingival. See Free gingival graft.
Fremitus, 67	landmarks of, 13f	microsurgical approach for, 168
Frequency distribution, 289, 289t	layers of, 5, 6f	Granuloma
Frictional keratosis, 295, 295f, 306t	leukemic infiltration of, 311	central giant cell, 321, 321f
Friedman flap, 107t	occlusal discrepancy effects on, 73	definition of, 294
Frisch flap, 107t	papilla of, 2	peripheral giant cell, 297, 297f-298f, 298t
Full-mouth bleeding on probing, 269	physiologic pigmentation of, 304, 304f	pyogenic, 297, 297f-298f, 298t
Full-mouth bleeding score, 88	recession of. See Gingival recession.	Greater palatine foramen, 261
Full-mouth disinfection, 101b, 101-102	ridges of, 7	Growth and differentiation factor 5, 136t, 137
Full-mouth plaque score, 88	traumatic ulcer of, 295f	Growth factors
Full-mouth scaling and root planing, 101	Gingival cyst of adult, 316, 316f, 317t	bone morphogenetic proteins, 136t, 137
Full-thickness flap, 161–162, 277f	Gingival diseases	definition of, 132, 136
Functional ankylosis, 181	classification of, 20b-21b	enamel matrix derivative, 136t, 138, 138f
Fungal infections	dental plaque-induced, 20b	fibroblast growth factor 2, 136t, 137
description of, 300b, 300–301, 301f, 301t	non-plaque-induced, 20b, 29	growth and differentiation factor 5, 136t,
medications for, 335	Gingival grafts, autogenous, 262	137
Furcation	Gingival groove, 2, 5	osteoinduction uses of, 247
definition of, 45	Gingival margins description of, 279	in periodontal tissue engineering, 136t, 136–140
description of, 11, 15 morphology of, 48	postsurgical regrowth of, 283t	platelet-derived, 136–137
Furcation arrow, 17, 45, 48, 50	recession of, 91	platelet-rich concentrates, 136t, 138–139,
Furcation defects	Gingival recession	139f
classification of, 48, 49t	age and, 254	teriparatide, 136t, 139–140
guided tissue regeneration for, 125-126	Cairo classification of, 257t	Guided bone regeneration
morphology of, 127	classification of, 255, 256f, 257t-258t	description of, 136
open flap debridement for, 125	connective tissue graft for, 165	horizontal ridge augmentation uses of
Furcation destruction, 16	definition of, 254, 276	barrier membranes for, 223-225, 224b,
Furcation entrance	etiology of, 255	224f-226f
definition of, 45	illustration of, 255f	biologic principle of, 223
location of, 48, 48t	Miller classification of, 255, 256f	block grafting, 227-228, 228f
Furcation fornix, 45	noncarious cervical lesions with, 263	bone grafts in, 223, 225, 227, 227t
Furcation invasion, 15	occlusal trauma and, 73	titanium mesh used in, 224
Furcation involvement	in orthodontic therapy, 91	horizontal ridge defects treated with, 221
cervical enamel projections and, 45	orthodontics and, 277, 277f	osteogenic, 237
definition of, 45	precipitating factors for, 255	principles of, 222
description of, 11, 15–16, 16f, 40	predisposing factors for, 255	ridge split versus, 228
in periodontal risk assessment, 270	prevalence of, 254	type I, 237
Fusobacterium nucleatum, 26, 27f	treatment of, 137–138	type II, 237
G	connective tissue graft, 258f	type III, 237, 238f
	free gingival graft, 258f, 259t	vertical bone augmentation uses of,
Gamma-aminobutyric acid, 331	objectives, 257 outcomes, 258–260, 260t	236–237, 238f Guided surgery, 187
GBR. See Guided bone regeneration.		Guided strigery, 187 Guided tissue regeneration
Gene-delivery therapy, 135, 135t General anesthesia, 330, 330t	soft tissue grafting, 258 techniques, 257–258	barrier membranes used in. See Barrier
Genetic disorders	untreated, 258–259	membranes.
oral manifestations of, 321, 322t	Gingival sulcus, 13f	biologics added to, 124
periodontitis associated with, 32	Gingival zenith, 276, 280, 280f	bone grafts with, 122
Genetics, as risk determinant, 39	Gingivectomy	clinical considerations for, 124–126
Gestational diabetes mellitus, 37–38	illustration of, 161f	complications of, 159f, 169
		_

	Nor for Public	
criteria for, 118–119	Hyalinization, 27	immediate, 186t, 186-187
definition of, 118	Hydrocodone bitartrate, 333	marginal bone loss affected by timing of,
discovery of, 119	Hydroxyapatite, 3, 43, 124	204–205
illustration of, 119f–120f	Hyperventilation, 340	Implant placement
interproximal flap closure after, 168t	Hypoglycemic coma, 339	description of, 178, 186t
intrabony defects treated with, 90	Hypotension, postural, 338	early, 186t
open flap debridement versus, 125	1	immediate, 178, 186t, 190
oral hygiene and, 126	Thummofon 220	marginal bone loss affected by timing of, 204–205
outcomes for, 124–126 postoperative complications of, 127–128	Ibuprofen, 328 Immediate functional loading, 187	sinus augmentation and, 248–249
principles of, 222	Immediate implant placement, 178, 186t, 190	subcrestal, 199–200, 200f
rationale for, 118–119, 167	Immediate nonfunctional loading, 187	two-stage protocol for, 248
smoking effects on, 37, 126–127, 159f	Immediate restoration, 187	Implant positioning and proximity
studies of, 120t	Impacted tooth. See Tooth impaction.	to adjacent dentition, 200–201
variations of, 128	Implant(s)	to adjacent implants, 201
Gummy smile, 280	body of, 183t, 183-184	to alveolar crest, 199-200
	bone-to-implant contact, 183	apicocoronal, 189-190, 272
Н	complications of, 188	buccolingual position, 190
Hairy leukoplakia, 306t	components of, 182	mesiodistal position, 189
Half-life, 324	connection of, 184–185	prosthetically driven approach to, 220
Hand-foot-and-mouth disease, 300	crown-to-implant ratio, 184, 185t	Implant surgery
Head and neck radiotherapy, 321, 322t	definition of, 181	complications of, 188
Healing. See Wound healing.	design of, 182	definition of, 181
Heart attack. See Myocardial infarction.	diameter of, 184t, 198	Implant systems
Hemangioma, 309t	failure of, 188, 189t, 203	description of, 183
Hemoglobin A1c, 38	guided surgery for, 187 horizontal disease between, 200–201	morphology of, 197 Implant-supported fixed partial restorations
Hemophilia, 342 Hemostasis, 169	indications for, 91	188
Heparin, 335	length of, 184, 185t, 197–198, 198t	Incidence, 24, 289
Hereditary gingival fibromatosis, 322t	loading of, 186t–187t, 186–187	Incisional biopsy, 307–308, 308f
Herpangina, 300	marginal bone loss around, 187–188, 194	Index
Herpes simplex virus, 299, 299f, 335	morphology of, 183	definition of, 24
Herpetic gingivostomatitis, 299, 299f	narrow, 184, 196, 198	in periodontics, 25b
Herpetiform recurrent aphthous stomatitis,	occlusal trauma and, 72-73	Indirect restorations
296	osseointegrated, 181, 185	crown-to-root ratio for, 282-283
HERS. See Hertwig epithelial root sheath.	performance of, 187-188	preparation designs for, 283, 283f
Hertwig epithelial root sheath	peri-implant attachment apparatus for, 9	Infection(s). See also specific infection.
in accessory canal formation, 54	periodontal ligament space around, 9	antibiotics for, 325
anatomy of, 4–5	periodontitis classification scheme for, 19	postsurgical, 325
definition of, 2	placement of, 91	Infectious diseases
in enamel pearl formation, 47	platform switching/platform-switched,	autoimmune, 302f–303f, 302–303
epithelial diaphragm of, 4 epithelial rest cells of, 55	184, 189–190, 196, 196f, 201	fungal, 300b, 300–301, 301f, 301t herpes simplex virus, 299, 299f
Heterogeneity analysis, 293	primary stability of, 181 probing at site of, 13t, 271	human papillomavirus, 299–300
Histoplasma capsulatum, 301	prosthetic complications of, 188	lichen planus, 302, 303f, 306t, 307
Histoplasmosis, 301	short, 184, 185t, 197–198	mucous membrane pemphigoid, 303
Hopeless teeth	soft tissue dehiscence around, 263	oral candidiasis, 300b, 300t, 300–301
forced eruption of, 279, 279f	success of, 188, 194	pemphigus vulgaris, 303
periodontium affected by, 59-60	surface of, 183-184, 184t, 195	Sjögren syndrome, 303
Horizontal bone augmentation	surgery-related complications of, 188	varicella zoster virus, 300
block grafting for, 227-228, 228f	survival of, 187, 189t, 227, 245	viral, 299f, 299-300
guided bone regeneration for. See Guided	technical complications of, 188	Inflammatory diseases, 32
bone regeneration.	teeth and, structural differences between,	Infraorbital artery, 244
principles of, 222	9, 181, 182f, 182t	Injectable scaffolds, 140
ridge deficiency classifications, 220–222,	threaded, 183, 183t	Inlay grafting, 237, 238f
221f-222f	tissue-level, 201	Insertion torque, 203–204, 204t
ridge split for, 228	titanium plasma sprayed Straumann, 183	Insulinlike growth factor, 136 Interdental contacts, 284–285
techniques for, 223–228, 224f–226f, 227t	two-piece, 201, 202f width of, 184, 184t	Interdental contacts, 264–263 Interdental gingiva, 7
tissue expansion, 228 vertical bone augmentation and, 222f	zirconia, 190	Interdisciplinary treatment
Horizontal fibers, 2t	Implant abutment	periodontic-endodontic interrelationship
Horizontal furcation destruction, 16	connections, 197, 197t	285
Host-modulating agents, 151–152	definition of, 181	periodontic-orthodontic interrelationship
HPV. See Human papillomavirus.	properties of, 195	276–279
HSV. See Herpes simplex virus.	Implant fixture, 181, 183	periodontic-prosthodontic
Human Microbiome Project, 26	Implant loading	interrelationship, 279–285
Human papillomavirus, 299–300, 310	early, 186t	Interleukin-1, 19

	M Publication	
Intermediate bifurcational ridge, 45, 53	M 2	Maxillary antrum
International normalized ratio, 334-335	M2 macrophages, 238	definition of, 242
International Workshop for a Classification	Macrolides, 326t	mucosa of, 243
of Periodontal Diseases and	Macule, melanotic, 304, 305f	Maxillary artery, 244
Conditions (1999), 19, 20b	Malignant disorders	Maxillary first premolars
Interproximal contacts, open, 58	leukoplakia, 306f, 306–307	furcation entrance on, 48t
Interproximal devices, 98	lichen planus, 302, 303f, 306t, 307	furcation involvement, 16
Interradicular distances, 52, 52t	Malignant neoplasms	root concavities around, 51, 51t
Interradicular fibers, 2t	characteristics of, 307t	Maxillary molars
Intrabony defects	excisional biopsy of, 308, 308f, 308t	cervical enamel projections in, 45
description of, 52, 59, 60t, 108	incisional biopsy of, 308, 308f, 308t	extraction of, 176f
enamel matrix derivatives for, 138f	leukemia, 311	first
guided tissue regeneration for, 125-126	lymphomas, 311, 311f	root concavities around, 51, 51t
mesially tilted molars associated with, 278	metastasis of, 311-312, 312f	root surface area for, 51, 51t
morphology of, 127	osteosarcoma, 310-311, 311f	furcation entrance on, 48t
open flap debridement for, 125	squamous cell carcinoma, 308-310,	furcation involvement, 16
orthodontic movement into, 278	309f-310f	third
Intramembranous ossification, 3	TNM staging of, 310	extraction of, 59, 60t
Irrigation, 98	Mandible	impaction of, 59
The second secon	bones of, 173	Maxillary septum, 244
J	symphysis of, autogenous grafts from,	Maxillary sinus
Junctional epithelium, 6–8, 8t, 201	228f, 233–234	anatomy of, 242–244, 243f, 243t
Juvenile periodontitis. See Aggressive	Mandibular molars	augmentation of. See Sinus augmentation.
periodontitis.	accessory canals in, 54	borders of, 243t
K	cervical enamel projections in, 45	dimensions of, 242–243
	first	ostium of, 242, 243f
Keratin, 5	root concavities around, 51, 51t	septum of, 244
Keratinized gingiva	root surface area for, 51, 51t	vascularization of, 244, 245f
clinical examination of, 14	furcation entrance on, 48t	Maxillary sinus membrane
illustration of, 6f	furcation involvement, 16, 17	anatomy of, 242–243
width of, 14, 15b	third	perforation of, 249, 249b
Keratinized mucosa, 210, 212, 212f	extraction of, 59, 60t	Maximum intercuspation, 93f
Keratocyst, odontogenic, 318, 318f Keratosis	impaction of, 59	Median rhomboid glossitis, 301t Medical emergencies
	Marginal bone loss	adrenal insufficiency, 339
definition of, 294	etiology of, 194-195	allergic reactions, 340–341
frictional, 295, 295f, 306t Kirkland flap, 107t	factors that affect	anaphylaxis, 340–341
Kirkianu nap, 107t	abutment, 195–196	angina pectoris, 337, 343
L	biologic, 201–203, 202f, 202t	angioedema, 341
Lamellar bone, 3	implant length, 197–198, 198t	asthma, 339–340
Lamina dura. See Alveolar bone proper.	implant loading, 204–205	bleeding disorders, 342
Lamina propria, 3, 7	implant placement, 204–205	cardiac arrest, 343–344, 344t
Langerhans cells, 6	implant positioning, 199–201, 200t	chest pain, 343
Laser(s)	implant size, 197–199	choking, 344
definition of, 98	implant width, 198–199	emergency kit for, 344, 345t
nitrous oxide contraindications, 333	implant-abutment connection, 197, 197t	epileptic seizures, 341
peri-implantitis treated with, 217t	implant-abutment interface, 195–197	foreign body aspiration, 344
types of, 100	insertion torque, 203–204, 204t	hyperventilation, 340
Laser-assisted new attachment procedure,	list of, 195	hypoglycemic coma, 339
108	mechanical, 203–204, 204t	loss of consciousness, 338–339
Lateral periodontal cyst, 316, 316f, 317t	metal particles, 204 occlusal forces, 203	myocardial infarction, 343
Lentivirus, 135, 135t	occlusal overload, 203	postural hypotension, 338
Leukemia, 311	peri-implant soft tissues, 203	respiratory distress, 338–340
Leukoedema, 306t	supracrestal attached tissues, 201, 202f,	summary of, 337, 337b
Leukoplakia, 306f, 306-307	202t	treatment of, 87
Levels of evidence, 289, 290t	implants and, 187–188, 194	vasovagal syncope, 338
Levofloxacin, 326t	onset of, 194	Medication-related osteonecrosis of the jaw,
Lichen planus, 302, 303f, 306t, 307	peri-implantitis and, 194, 205	320, 320f
Lipoma, 309t	physiologic, 205	Melanoma, mucosal, 304-305, 305f
Local anesthesia, 334	in tissue-level implants, 201	Melanotic macule, 304, 305f
Löe and Silness Index, 98	Marginal ridge discrepancies, 59	Membrane tack, 220
Loma Linda-Lund studies, 111-113, 112t	Marquis color-coded probe, 12b	Meperidine, 333
Long junctional epithelium, 165, 168	Masticatory mucosa, 5	Merkel cells, 6
Lorazepam, 331–332	Matrix metalloproteinase inhibitors, 151–152	Merritt B probe, 12b
Loss of consciousness, 338–339	Matrix metalloproteinases, 36, 145f, 148,	Mesenchymal stem cells, 134-135, 235
Lymphangioma, 309t	151–152	Mesiodistal position, of implant, 189
Lymphomas, 311, 311f	Maxilla, 173	Meta-analysis, 288, 289, 290t-291t, 292-293

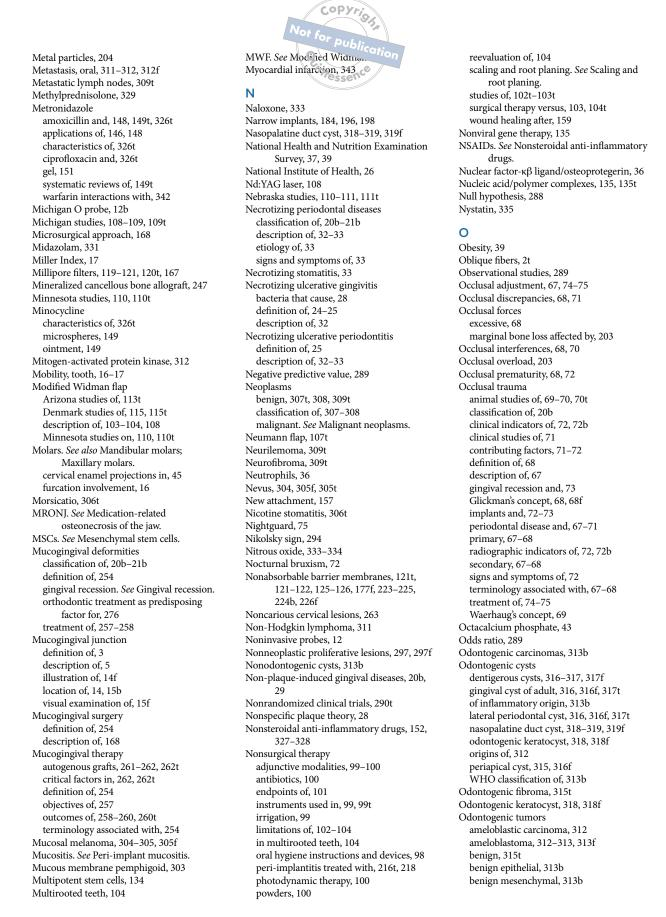

benign mixed epithelial and mesenchymal,	Papillae, 7	progression of, 213
313b	Papillon-Lefèvre syndrome, 322t	risk factors for, 91, 211–212
odontoma, 314, 314f	Para-aminobenzoic acid, 334	risk indicators, 212
origins of, 312	Paracoccidioidomycosis, 301, 301f	severity classifications for, 217–218
unicystic ameloblastoma, 313–314, 314f	Parafunctional habits, 87	smoking and, 211-212
WHO classification of, 313b	Paranasal sinuses, 242–243	supportive periodontal therapy effects on
Odontoma, 314, 314f	Partial septum, of maxillary sinus, 244	incidence of, 268
Onlay block grafting, 236, 236f	Partial thromboplastin time, 335	treatment of, 214-218, 216f, 217t
Open curettage, 107	Particulate graft, 220	Periodontal abscesses, 20b
Open flap debridement, 121, 125, 161	Passive eruption, 276, 280	Periodontal attachment, 1
Open interproximal contacts, 58	PD. See Probing depth.	Periodontal chart, 94f
Opioids, 332b, 332-333	PDGFs. See Platelet-derived growth factors.	Periodontal disease. See also Gingivitis;
Oral candidiasis, 300b, 300t, 300-301, 335	PDL. See Periodontal ligament.	Periodontitis.
Oral epithelium, of gingiva, 6	Pedicle flaps, 161	alcohol and, 40
Oral fistula, 315	Pemphigus vulgaris, 303	epidemiology of, 24–26
Oral hygiene instructions	Penicillin, 326t	metronidazole for, 148
description of, 98	Periapical cyst, 315, 316f	occlusal trauma and, 67–71
guided tissue regeneration and, 126	Peri-implant attachment apparatus, 9	overhanging restorations and, 284
Loma Linda–Lund studies on, 111, 112t	Peri-implant defects, 216–218	pathophysiology of, 24
Oral museus	Peri-implant diseases classification of, 21b	prevalence of, 24–26 progression of, 30, 31t, 267
Oral mucosa anatomy of, 5		risk determinants for, 35b, 39
masticatory, 5	diagnosis of, 209–210 etiology of, 210	risk factors for, 24, 35b, 36–39
Oral papilloma, 300	keratinized mucosa in, 212, 212f, 215f	risk indicators for, 35b, 39–40
Oropharyngeal cancer, 299	prevalence of, 210, 211t	risk markers for, 35b, 40
Orthodontic movement	prognosis for, 214	stress and, 40
forced eruption as, 278, 279f	residual cement as cause of, 212	systemic antibiotics for, 145
into intrabony defects, 278	risk factors for, 211–212	Periodontal disease stability, 268
Orthodontics	risk indicators for, 212	Periodontal flaps. See Flaps.
description of, 91	treatment of, 214-218, 215f-216f, 217t	Periodontal health
gingival recession associated with, 277,	Peri-implant health status, 271-272	definition of, 25
277f	Peri-implant lesions, 214f	orthodontics effect on, 277, 278f
periodontal health affected by, 277, 278f	Peri-implant maintenance therapy, 211	overhanging restorations and, 284
periodontics and, 276-279	Peri-implant mucosa, 203	Periodontal inflammation, 25b
Osseointegrated implant, 181	Peri-implant mucositis	Periodontal ligament
Osseointegration, 3, 9, 181, 185	definition of, 209	collagen in, 2
Osseous defects	diagnosis of, 209	composition of, 2
definition of, 118	etiology of, 210	definition of, 1, 3
repair of, 124	illustration of, 272f	dental implants and, 9
Osseous gurgory	peri-implantitis and, diagnostic differences between, 272, 272f	extracellular matrix of, 2 fibers of, 1–2, 2t, 278
Osseous surgery	prevalence of, 210, 211t	fibroblasts in, 1–2
angular bone defects treated with, 162 description of, 108	probing measurements with, 13t	occlusal loading-related stress on, 67
healing after, 162–163	prognosis for, 214	origin of, 1–2
nonrestorable teeth treated with, 281–282,	risk factors for, 210–211	Sharpey fibers of, 2–3, 174
282f	treatment of, 214, 215t	Periodontal maintenance. See also Supportive
Ossifying fibroma, 319t	Peri-implant soft tissues	periodontal therapy.
Ostectomy, 90f, 107	maintenance of, 271–272	definition of, 266
Osteogenic guided bone regeneration, 237	marginal bone loss affected by, 203	intervals for, 257
Osteomyelitis, 319–320	Peri-implantitis	Periodontal membrane. See Periodontal
Osteonecrosis of the jaws, 320f, 320-321	cone beam computed tomography of, 210	ligament.
Osteopenia, 39	definition of, 209	Periodontal pathogens, 36. See also Bacteria;
Osteoplasty, 90f	diagnosis of, 209, 210f, 272f	specific pathogen.
Osteoporosis, 39, 139	etiology of, 210	Periodontal plastic surgery
Osteosarcoma, 310–311, 311f	histopathologic characteristics of, 212–213	definition of, 254
Osteotome, 242, 245	illustration of, 210f, 272f	description of, 259
Overhanging restorations, 58, 58t, 270, 284	implant failure caused by, 203	factors that affect, 262–263
Overhangs, 45, 58, 58t	implant surface roughness and, 184	Periodontal pockets biofilm-induced, 55
Oxycodone, 333	keratinized mucosa in, 212, 212f, 215f	
P	marginal bone loss and, 194, 205	description of, 11
Palatal exostosis, 56, 56t	onset of, 213 peri-implant mucositis and, diagnostic	Periodontal probes, 12, 12b Periodontal regeneration. <i>See also</i> Guided
Palatal groove, 47	differences between, 272, 272f	tissue regeneration.
Palatal harvesting, 166–167	predisposing factors for, 213t	autogenous bone grafts as scaffolds for, 140
Palatal tissue thickness, 261	prevalence of, 210, 211t	barrier membrane for, 119
Palatoradicular grooves, 53–54, 54t	probing measurements with, 13t, 272f	definition of, 167
Panic attack. See Hyperventilation.	prognosis for, 214	platelet-derived growth factor-BB for, 136
		=

	grading of, 19	
procedures for inducing, 167	grading of, 12	Pluripotent stem cells, 134
β-tricalcium phosphate use in, 140	illustration of, 30f	Pocket depth
Periodontal risk assessment	metronidazole and amoxicillin for, 149t	definition of, 13
bleeding on probing, 269	necrotizing ulcerative, 25, 32-33	in periodontal risk assessment, 269
description of, 84	palatoradicular grooves and, 54	smoking effects on, 111
determination of, 269–270	pathogens that cause, 19	Polyglycolic acid, 122
diagram of, 270f	peri-implantitis risks, 211	Polylactic acid, 122
patient level, 269–270	prevalence of, 25, 98	Polymer-based membranes, 122
pocket depth, 269 site level, 271	racial predilection of, 39 radiographic diagnosis of, 17	Porcelain-fused-to-metal restorations, 56–57 Porphyromonas gingivalis, 26, 28, 100, 144
tooth level, 270–271	smoking and, 269	Positive predictive value, 289
Periodontal stability, 80–81	staging of, 19	Posterior superior alveolar artery, 244, 250
Periodontal status	systemic antibiotics for, 145	Postprophylaxis abscess, 104
diabetes mellitus and, 38t	systemic diseases as cause of, 21b, 29, 32	Posttreatment peri-implantitis, 13t
smoking and, 37t	Periodontium	Postural hypotension, 338
Periodontal support	components of, 1	Power analysis/calculation, 288
indices for assessing, 25b	connective tissue structure of, 118	Prediabetes, 38
residual, 270	definition of, 3	Prefabricated scaffolds, 140
Periodontal surgery	dental materials' effect on, 56–57	Prevalence
blood loss during, 169	open interproximal contacts' effect on, 58	of aggressive periodontitis, 26
infection after, 169	orthodontic movement effects on, 277–278	definition of, 25, 289
Periodontal therapy	retained hopeless teeth effects on, 59-60, 60b	of enamel projections, 46t of gingival recession, 254
azithromycin and, 146 esthetic parameters for, 279–280	Periodontosis. See Aggressive periodontitis.	of gingivitis, 25
goal of, 86–87	Peripheral giant cell granuloma, 297,	of peri-implant diseases, 210, 211t
maintenance phase of, 89, 89f	297f–298f, 298t	of peri-implant mucositis, 210, 211t
orthodontics and, 91	Peripheral ossifying fibroma, 297, 297f–298t,	of peri-implantitis, 210, 211t
phases of, 89f	297t	of periodontal disease, 24–26
restorative phase of, 88-89, 89f	PFM restorations. See Porcelain-fused-to-	of periodontitis, 25, 98
supportive, 88–89, 91	metal restorations.	of tooth loss, 26
surgical phase of, 88, 89f	Pharmacology, 324	Preventive maintenance. See Periodontal
tooth survival after, 85	Photodynamic therapy, 100, 217t	maintenance.
Periodontal tissue engineering	Physiologic bone loss, 194	Prevotella intermedia, 26
advances in, 141	Physiologic bone remodeling, 210f	PRF. See Platelet-rich fibrin.
blood supply for, 133	Physiologic pigmentation, 304, 304f	Prilocaine, 334 Primary endodontic lesion, 285
cell-based, 133, 134t, 134–135 cells in, 132, 134t, 134–135	PICOS questions, 288, 292 Pigmented disorders, 304f–305f, 304–305,	Primary intention, wound healing by, 157,
challenges associated with, 141	305t	165
components of, 132–133, 133f	Placebo, 324, 327	Primary occlusal trauma, 67–68
definition of, 132	Plaque	Primary periodontal lesion, 285
gene-delivery therapy, 135, 135t	definition of, 47	Primary wound closure, 222, 222f
goals of, 132	ecological hypothesis of, 28	Primary wound healing, 157
growth factors. See Growth factors.	indices for assessing, 25b	PRISMA, 289
mechanical loading, 133	nonspecific theory of, 28	Probes, periodontal, 12, 12b
pathogen control, 133	pathogenetic theories of, 28	Probing
scaffolds, 133, 140–141	roughness threshold effects on, 57	bleeding on. See Bleeding on probing.
signals in, 133	specific theory of, 28 subgingival, 57, 69, 102, 144	suppuration on, 271 Probing depth
Periodontal treatment needs, 25b Periodontics	Plaque control, 109	description of, 11–13, 12b, 13t, 14f
endodontics and, interrelationship	Plaque-induced gingival diseases, 20b	minocycline microspheres effect on, 149
between, 285	Plaque-induced gingivitis	nonsurgical versus surgical therapies for,
indices used in, 25b	definition of, 28	103
Periodontitis	description of, 28-29, 266	in occlusal trauma, 71
advanced examination of, 19	signs and symptoms of, 29	periodontitis and, 40
aggressive. See Aggressive periodontitis.	Plasma cell gingivitis, 297	Probing force, 13t
biomarkers for, 19	Plasmablastic lymphoma, 311, 311f	Probing measurements, 13t
chronic. See Chronic periodontitis.	Plasmids, 135, 135t	Progenitor cells, 132
classifications of	Platelet-derived growth factors, 136–137	Prognosis
International Workshop for a	Platelet-rich concentrates, 136t, 138–139,	case presentation of, 95–96
Classification of Periodontal	139f Platelet-rich fibrin, 139, 235	classification systems for, 82, 82t–84t definition of, 79
Diseases and Conditions (1999), 19, 20b	Platelet-rich growth factors, 138–139, 235	diagnostic, 79
World Workshop (1989), 18, 18b	Platelet-rich plasma, 124, 134, 138–139, 139f,	duration of, 82
World Workshop (2017), 19, 21b, 95	235	endpoints of, 79–81
definition of, 25, 29	Platform switching/platform-switched	factors for, 81, 81b
diabetes mellitus and, 38	implants, 184, 189–190, 196, 196f, 201	prosthetic, 79
forms of, 29	Plunger cusps, 47, 58–59	therapeutic, 79

	age, 39	
Proinflammatory cytokines, 19	age, 39	Arizona studies of, 113
Prostaglandin E2, 152	classification of 35b definition of 35	azithromycin and, 147t
Prosthetic prognosis, 79		contaminated cementum removal for, 99
Proteoglycans, 2	genetics, 39	critical probing depth for, 114
Prothrombin time, 334	race, 39	definition of, 98
PRP. See Platelet-rich plasma.	sex, 39	Denmark studies of, 115, 115t
Pseudomembranous candidiasis, 301t, 306t	Risk factors classification of, 35b	effectiveness of, 103 full-mouth, 101
Pulpal-periodontal relationship, 55 Pulpitis, 55	definition of, 35	full-mouth disinfection versus, 102
<i>P</i> -value, 293	diabetes mellitus, 37–38, 38t	healing after, 159
Pyogenic granuloma, 297, 297f–298f, 298t	pathogenic bacteria, 38	lasers with, 100
Pyorrhea alveolaris, 67	peri-implant mucositis, 210–211	metronidazole gel versus, 151
,	peri-implantitis, 211–212	Minnesota studies of, 110, 110t
Q	smoking, 36–37	with modified Widman flap, 103-104
Quigley Hein Index, 98	Risk indicators	quadrant, 101b, 101-102, 102t
Quorum sensing, 26	alcohol, 40	randomized clinical trials of, 147t
_	classification of, 35b	studies of, 102t-103t
R	definition of, 35	subgingival irrigation with, 98
Race, as risk determinant, 39	obesity, 39	systemic antibiotics after, 145–146, 147t
Radicular cysts, 318–319	osteoporosis, 39	wound healing after, 159
Radiographic bone loss	peri-implantitis, 212	Schiller's iodine test, 15b
description of, 269	rheumatoid arthritis, 40	Schneiderian membrane, 242
indices for assessing, 25b	stress, 40	Schwannoma, 309t
smoking and, 36	Risk markers	Sealed canals, 55
Radiographic interpretation, 17 Radiotherapy, 321, 322t	bleeding on probing, 40 classification of, 35b	Secondary intention, wound healing by, 157, 166
Randomized clinical trials, 290t	crestal lamina dura, 40	Secondary occlusal trauma, 67–68
Reactive lymph nodes, 309t	definition of, 35	Sedation
Reattachment, 158	furcation involvement, 40	levels of, 330, 330t
Recall maintenance. See Periodontal	probing depth, 40	opioids for, 332b, 332-333
maintenance.	Risk predictor, 35	Seizures, 341
Receptor advanced glycation end products,	Risk-of-bias assessment, 293	Sensitivity, 289
38	Rivaroxaban, 335	Sex, as risk determinant, 39
Recession	Roll technique, 15b	Sharpey fibers, 2-3, 174
definition of, 11, 276	Root canals, accessory, 54–55, 55f	Short implants, 184, 185t, 197–198
gingival. See Gingival recession.	Root complex, 47	Shoulder margin, 283, 283f
recording of, 13	Root concavities, 47, 51, 52t	Sinus
Recombinant human bone morphogenetic	Root morphology, 50–51	definition of, 242
protein 2, 235	Root planing, 98. <i>See also</i> Scaling and root	maxillary. See Maxillary sinus.
Recombinant human platelet-derived growth	planing. Root proximity	Sinus augmentation allografts for, 247
factor, 124 Recurrent aphthous stomatitis, 295–296	characteristics of, 52	alloplasts for, 247
Residual cement, 212	classification for, 53, 53t	autogenous grafts for, 246–247, 248t
Restorations	definition of, 47, 52	barrier membranes for, 248
amalgam, 284	Root surface anomalies	bleeding caused by, 250
food impaction on, 284–285	accessory canals, 54-55, 55f	complications of, 249b, 249-250
indirect. See Indirect restorations.	cemental tears, 55-56	crestal approach, 245, 245f
overhanging, 58, 58t, 270, 284	cementicles, 43, 55	elevation, 242, 246
periodontium affected by, 284-285	intermediate bifurcational ridge, 45, 53	grafts for, 246-247, 248t
Restorative dentistry, 90	palatoradicular grooves, 53-54, 54t	implant placement and, 248-249
Restorative margin	Root surface area, 47, 50t, 50–51, 51b, 51f	lateral window approach, 245f, 245-246
location of, 57	Root trunk, 47	overview of, 242
status of, 57–58	S	techniques for, 242, 245–246
Rests of Serres, 312		terminology associated with, 242
Rete pegs, 3, 7	Scaffolds	transalveolar approach, 245, 245f xenografts for, 247
Reticular lichen planus, 302 Reversal agents	characteristics of, 140 computer-based designed and fabricated,	Sjögren syndrome, 303
flumazenil, 332	140–141	Smoker's melanosis, 304
naloxone, 333	injectable, 140	Smoking
rhBMP-2. See Recombinant human bone	prefabricated, 140	clinical attachment level affected by, 36–37
morphogenetic protein 2.	Scalers, 98–99	111
Rheumatoid arthritis, 40	Scaling	guided tissue regeneration affected by,
Ridge expansion, 220, 223, 228	coronal, 110, 111t	126–127, 159f
Ridge split, 228	definition of, 98	local effects of, 36, 37t
Ridge splitting, 220, 223	Scaling and root planing	peri-implantitis risks, 211-212
Risk assessment, 35	Actisite for, 150	periodontal disease and, 36-37, 37t
Risk determinants	adjunctive therapy for, 150	periodontal plastic surgery affected by, 262

	Publica	
in periodontal risk assessment, 269	Subgingival calculus, 26, 42,	Т
periodontitis and, 269	Subgingival irrigation, 98	T scores, 39
sinus augmentation complication risks,	Subgingival margins, 270	Tannerella forsythia, 26, 28, 36, 39, 144
250	Subgingival plaque, 57, 69, 102, 144 Sulcular epithelium, of gingiva, 6, 8t	Teeth. See also specific tooth entries.
systemic effects of, 36, 37t tooth loss risks associated with, 37	Supportive periodontal therapy	adjacent, implant positioning relative to,
wound healing affected by, 158, 250	definition of, 266	200–201
Socket, postextraction	description of, 88–89, 91, 266	crowding of, 44, 59, 271
bony walls of, 174	disease progression affected by, 267, 267t	hopeless, 59–60, 60b
epithelization of, 175t	goals of, 266	implants and, structural differences between, 9, 181, 182f, 182t
grafting of, 177	importance of, 266–268	mobility of, 16–17
healing of, 174–176, 175t	maintenance intervals, 257	multirooted, 104
immediate implant placement in, 178	peri-implant health affected by, 268	position-related conditions of, 59
Soft tissue augmentation, 91	peri-implantitis reductions with, 268	splinting of, 283
Soft tissue graft and grafting	recall system, 269	stabilization of, 75
connective tissue graft. See Connective	Supportive periodontal therapy risk assessment	Teriparatide, 136t, 139-140
tissue graft. definition of, 254	overview of, 268–269	Tertiary wound healing, 157
free gingival graft. See Free gingival graft.	patient level, 269–270	Tetracycline, 148–149, 326t
healing after, 163t, 163–167, 164f–166f,	Supportive periodontal therapy visit, 268, 272	Tetracycline fiber, 150–151
167b	Suppuration, 271, 319	Therapeutic prognosis, 79
palatal harvesting, 166-167	Supracrestal tissue attachment. See also	Threaded implants, 183, 183t 3D probes, 12
Soft tissue lesions	Biologic width.	3D-prioted, 12 3D-printed scaffold, 140
drug-induced gingival lesions, 296, 296b,	description of, 1, 8, 8t, 90, 90f	Thrombin, 138
296f	dimensions of, 202t	Tissue engineering, periodontal
focal fibrous hyperplasia, 297, 297f–298f,	marginal bone loss caused by, 201, 202f,	advances in, 141
298t	202t	blood supply for, 133
frictional keratosis, 295, 295f, 306t	Supragingival calculus, 26, 43, 44t, 101f	cell-based, 133, 134t, 134-135
giant cell fibroma, 297, 299 nonneoplastic proliferative lesions, 297,	Surgical crown lengthening, 281 Surgical nonregenerative therapies	cells in, 132, 134t, 134–135
297f–298f	Arizona studies of, 113, 113t	challenges associated with, 141
peripheral giant cell granuloma, 297,	Denmark studies of, 115, 115t	components of, 132–133, 133f
297f–298f, 298t	excisional new attachment procedure, 108	definition of, 132 gene-delivery therapy, 135, 135t
peripheral ossifying fibroma, 297,	flaps, 107t. See also specific flap.	goals of, 132
297f-298t, 297t	laser-assisted new attachment procedure,	growth factors. See Growth factors.
plasma cell gingivitis, 297	108	mechanical loading, 133
pyogenic granuloma, 297, 297f–298f, 298t	Loma Linda–Lund studies of, 111–113,	pathogen control, 133
recurrent aphthous stomatitis, 295–296	112t	scaffolds, 133, 140-141
traumatic ulcers, 294–295 Sonic scalers, 99	longitudinal studies on, 108–115, 109t–115t	signals in, 133
Specific plaque theory, 28	Michigan studies of, 108–109, 109t	Tissue expansion, 228
Specificity, 288, 289	Minnesota studies of, 110, 110t	Tissue inhibitors of matrix
Splint, 68, 72, 75	modified Widman flap, 108	metalloproteinases, 36 Titanium mesh, 231, 235
Splinting, of teeth, 283	Nebraska studies of, 110-111, 111t	Titanium particle release, 204
Split-thickness flap, 161t, 161–162	osseous surgery, 108	Titanium plasma sprayed Straumann
Spongy bone, 4t	Swedish studies of, 114, 115t	implants, 183
SPT. See Supportive periodontal therapy.	techniques in, 108	Titanium-reinforced expanded
Squamous cell carcinoma, 300, 308–310,	terminology associated with, 107	polytetrafluoroethylene, 121
309f-310f	Washington studies of, 113, 114t	TNM staging, 310
Statistical sensitivity, 288	Surgical regenerative therapies	Tobacco smoking. See Smoking.
Stellate reticulum, 312	bone grafts. See Bone grafts.	Tonic-clonic seizures, 341
Stem cells, mesenchymal, 134–135, 235 Stillman's cleft, 68, 73	guided tissue regeneration. See Guided tissue regeneration.	Tooth brushing, 98
Stomatitis	terminology associated with, 118	Tooth crowding, 44, 59, 271
denture-related, 301t, 335	Surgical therapy, nonsurgical therapy versus,	Tooth extraction
nicotine, 306t	103, 104t	dimensional tissue alterations after, 174–176
recurrent aphthous, 295-296	Swedish studies, 114, 115t	hard tissue alterations after, 174, 176
Stratum basale, 5, 6f	Symphysis bone block graft, 228f	remodeling after, 178
Stratum corneum, 5, 6f	Syncope, vasovagal, 338	socket
Stratum granulosum, 5, 6f	Systematic reviews, 288-289, 290t-291t	bony walls of, 174
Stratum spinosum, 5, 6f	Systemic antibiotics. See Antibiotics.	epithelization of, 175t
Streptococcus, 26, 27f	Systemic corticosteroids, 329	grafting of, 177
Streptococcus mutans, 28	Systemic diseases. See also specific disease.	healing of, 174–176, 175t
Stress, 40	evaluation of, 87	immediate implant placement in, 178
Studies, 289, 290t Subcrestal placement, of implants, 199–200,	periodontal manifestation of, 21b, 29, 32 Systemic mycoses, 301	soft tissue alterations after, 176
200f	Systemic mycoses, 501	Tooth grinding, 67
2001		Tooth impaction

1.6 6.45	odontogen. See Odon. mors.	THE C
definition of, 45	odontogeri). See Odon. mors.	Warfarin, 335, 342
third molars, 59	Type 1 diabetes rellitus, 37	Washington studies, 113, 114t
Tooth loss	Type 2 diabetes melinus, 37	White sponge nevus, 306t
annual, 80t	Type I error, 289	Wickham striae, 302
individual, 80	Type II error, 289	Widman flap
in periodontal risk assessment, 269		modified. See Modified Widman flap.
prediction of, 80	U	original, 107t
prevalence of, 26	Ulcer	Williams probe, 12b
quality of life affected by, 173	definition of, 294	World Workshop in Clinical Periodontics
ranking of, 81t	traumatic, 294–295	periodontitis classification, 18, 18b
rate of, 80	Ultrasonic instruments, 99, 215t	World Workshop on the Classification of
smoking as risk factor for, 37	UNC 15 probe, 12b	Periodontal and Peri-implant Diseases
studies of, 80t	Underwood's septa, 244	and Conditions (2017), 19, 21b, 95,
Tooth mobility, 16–17, 73, 110, 270	Unicystic ameloblastoma, 313-314, 314f	209–210, 255
Toothbrush, 98	,	Wound healing
Topical corticosteroids, 329–330	V	complications during, 168–169
Torus mandibularis, 294, 295f	Vaccine, human papillomavirus, 300	definition of, 157
Torus palatinus, 294	Varicella zoster virus, 300	factors affecting, 157–158, 158b
Total septum, of maxillary sinus, 244	Vascular cell adhesion molecule-1, 38	by first intention, 157
Totipotent stem cells, 134	Vasovagal syncope, 338	flaps, 159, 161–162
Transalveolar fibers, 2t	Verruca vulgaris, 300	gingivectomy, 159, 160t
Transseptal fibers, 7, 7t	Versican, 2	nonsurgical therapy, 159
Trauma, occlusal. See Occlusal trauma.	Vertical bone augmentation	osseous surgery, 162–163
Traumatic occlusal forces, 68, 75	allografts for, 235	phases of, 157, 158t
Traumatic ulcers, 294–295		•
	autogenous bone grafts for, 232–234, 233f–234f	primary, 157, 165, 261
Treatment plan		principles of, 157
case presentation of, 96	biologic agents for, 235	secondary, 157, 166, 261
definition of, 86	bone morphogenetic proteins in, 235	smoking effects on, 158, 250
goals in, 86–87	cells used in, 235	soft tissue grafting, 163t, 163–167,
Treatment planning	complications of, 238	164f–166f, 167b
case presentation of, 92–96	determining factors in, 231–232, 232f	swelling after, 169
dental implants, 91	guided bone regeneration for, 236–237,	tertiary, 157
endodontics, 90	238f	V
initial therapy, 87–88, 89f	healing after, 238	X
orthodontics, 91	horizontal bone augmentation and, 222f	Xenografts
preliminary phase, 87, 89f	inlay grafting for, 237, 238f	autogenous grafts and, 247
restorative dentistry, 90	onlay block grafting, 236, 236f	description of, 123t, 124, 227t
sequence of, 87–89	overview of, 231	horizontal ridge augmentation uses of,
systemic phase, 87, 89f	platelet derivatives used in, 235	227t
Trendelenburg position, 338f	techniques for, 231	sinus augmentation uses of, 247
Treponema denticola, 26, 28, 144	xenografts for, 234	vertical bone augmentation uses of, 234
Triazolam, 331	Vertical furcation destruction, 16	
ß-Tricalcium phosphate, 124, 136–137, 140,	Viral infections	Z
247	description of, 299f, 299-300	Zirconia implants, 190
Trigeminal ganglion, 299	medications for, 335	Zone of codestruction, 68, 68f
True negative, 289	von Willebrand disease, 342	Zone of irritation, 68, 68f
True positive, 288–289		
Tumors	W	

Waerhaug's concept, 69

bone, 313b