CASE STUDY- Mrs T



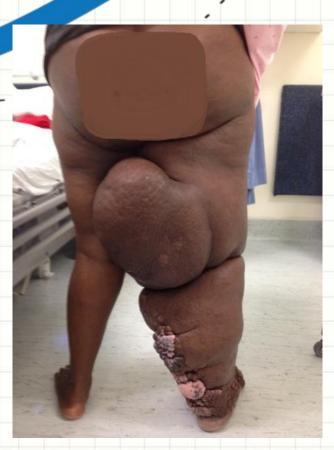

Then (Oct 2013)



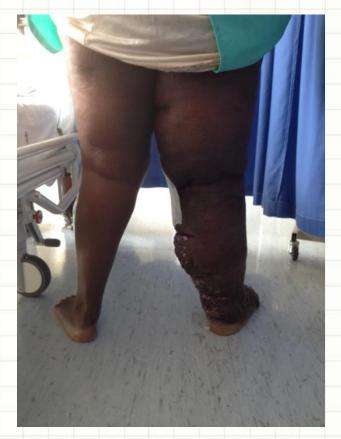

Now (Mar 2014)



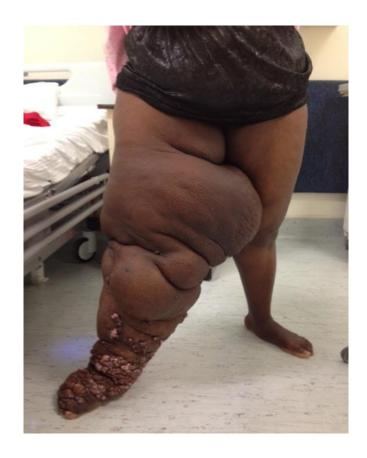

Previously given no hope

- 15 Year old condition
- Functionally handicapped
- Admitted for Cellulitis



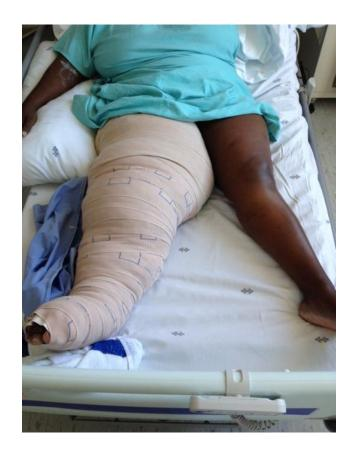

Mobiderm aided progress by:

- progressively softened fibrotic oedema / mass
- Softening & flattening Hyperkeratosis



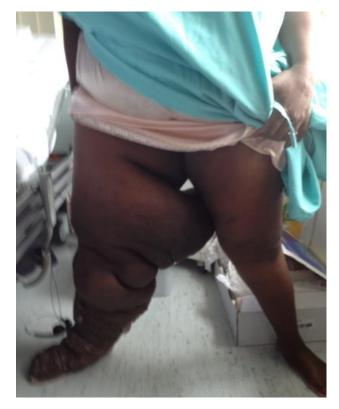

Constant Therapy Significant softening and reduction in volume within 2 weeks

A work in progress...

 Debulking surgery by plastic surgeon

Oct 2013



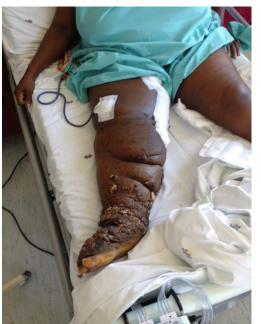

Mar 2014



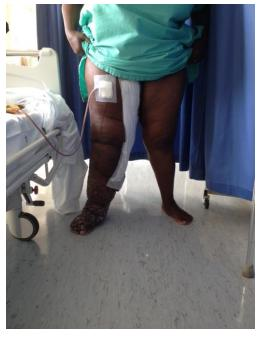

Quality of life returned!





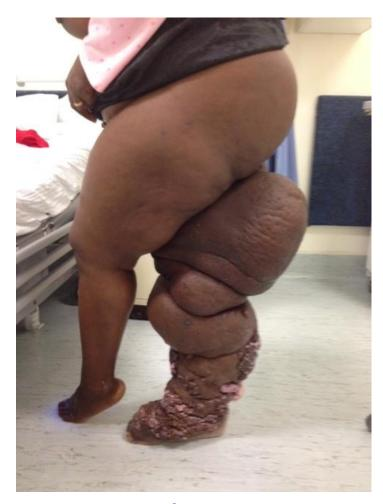

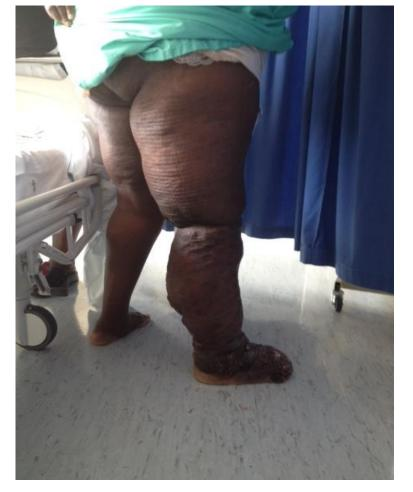

Then Now