

Submitted
by Dr. Laura Slack

He is on dialysis, diabetic
with severe PVD. S/P BKA
on left and amputation of
all toes on Rt.

Before treatment with
slough in center.



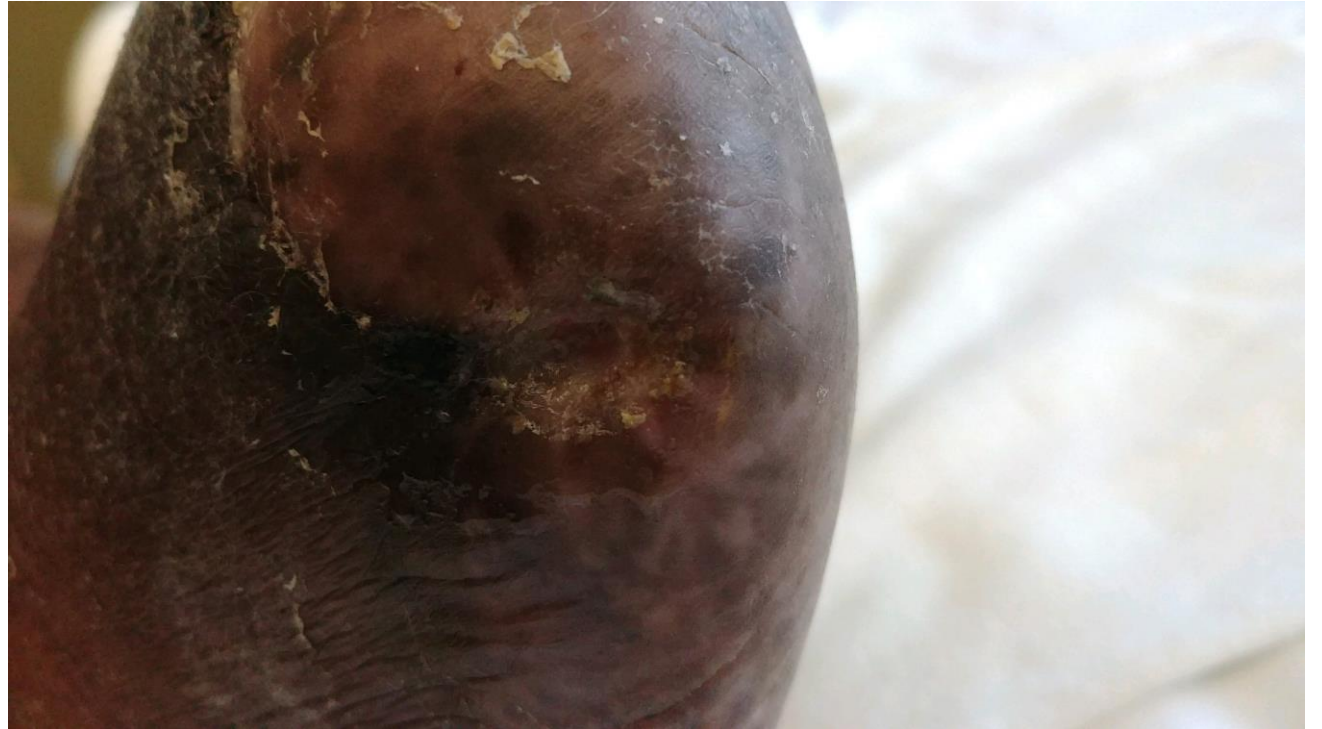

Submitted by
Dr. Laura Slack

- Slough removed and mask placed.
- Entire pack of CO2LiftPro was applied to the wound.



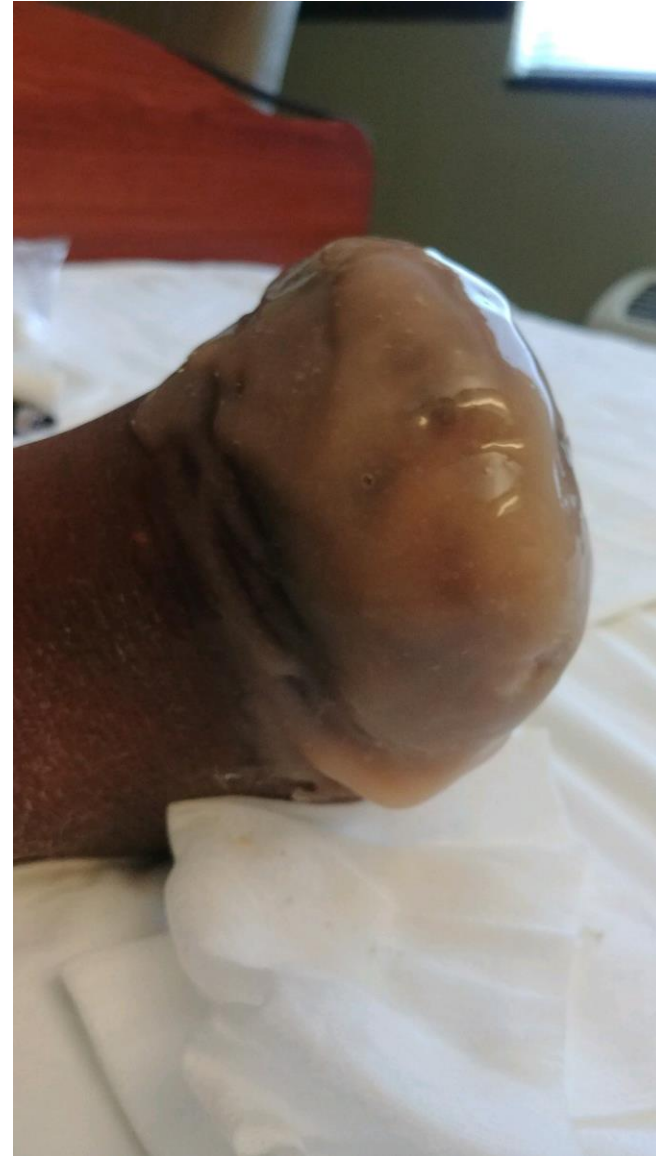

Submitted by Dr. Laura Slack

Wound After First Treatment



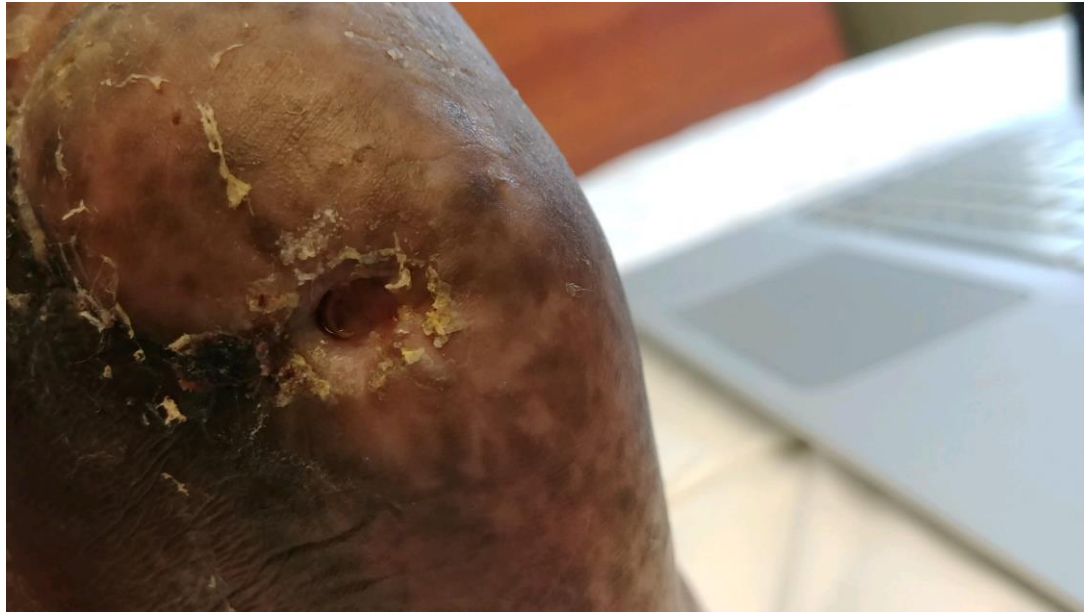

Wound After 4 Treatments



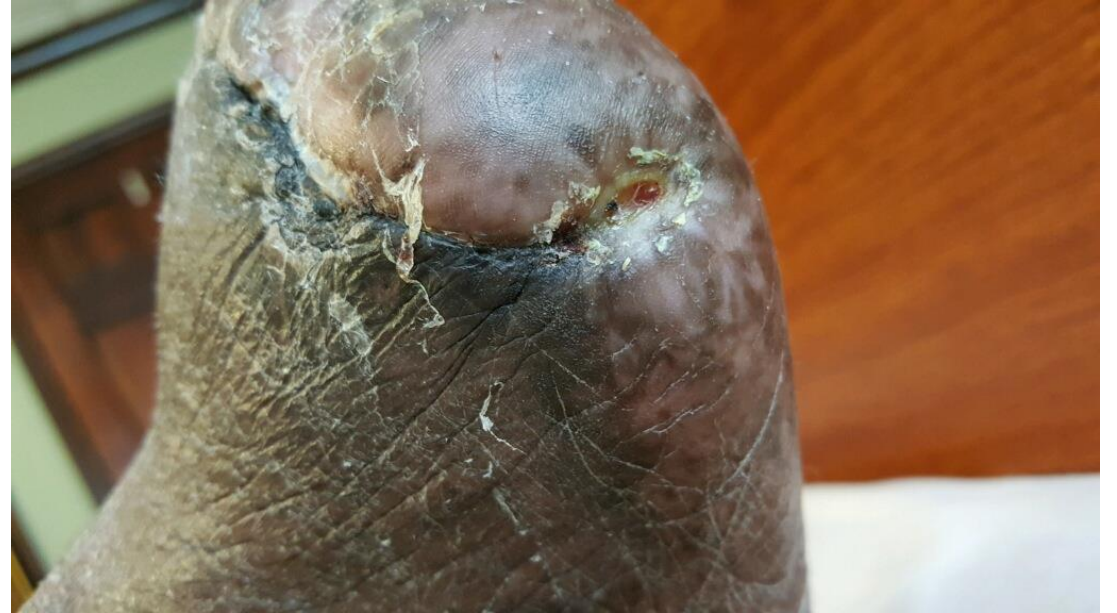

Conclusion

- CO2Lift Pro effectively healed a wound in 4 applications
- After 4 treatments only a pin point opening