

Mucositis and Thrush Case Report Using StellaLife VEGA Recovery Kit

Description

Patient with a long-standing bilateral buccal Mucositis.

Method

Patient was given StellaLife VEGA Oral Recovery Kit.

Conclusion

One month of treatment shows complete resolution of the lesion on the left side and over 80% resolution on the right side. Significantly accelerated healing observed with StellaLife VEGA Recovery Kit.



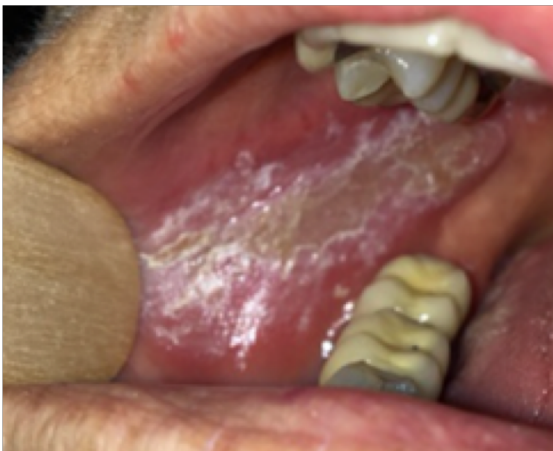

Right side before VEGA Recovery Kit



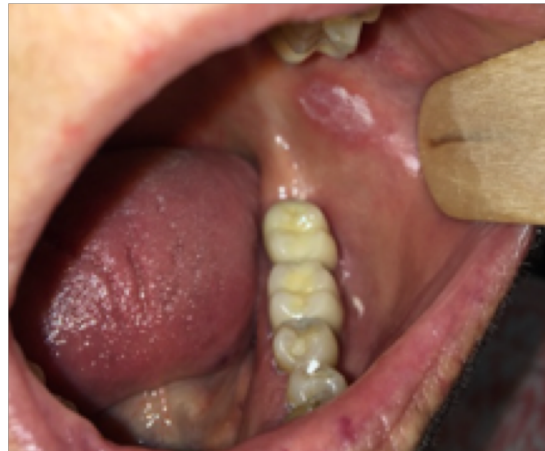

Left side before VEGA Recovery Kit



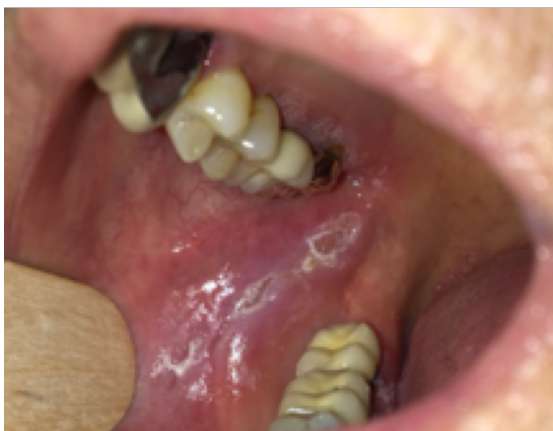

Right side after VEGA Recovery Kit



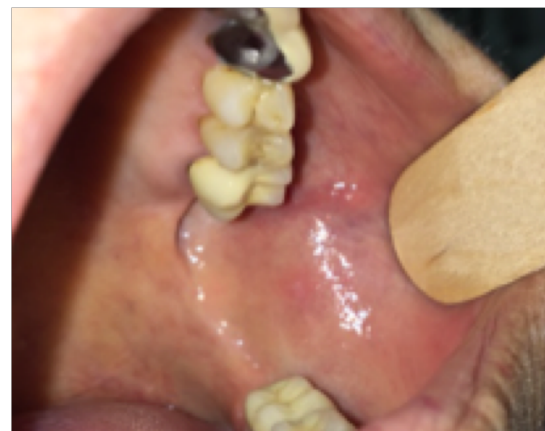

Left side after VEGA Recovery Kit

Courtesy of Dr. Jordan Ledger