

CASE REPORT

AGE OF PATIENT	40 YRS
WOUND TYPE	WOUND ULCER
AGE OF THE WOUND	3 MONTHS (BEFORE SYNERHEAL TREATMENT)
WOUND LOCATION	CALF OF THE LEG
CURRENT TREATMENT	SEESKIN P & SYNERHEAL GEL

Day 1



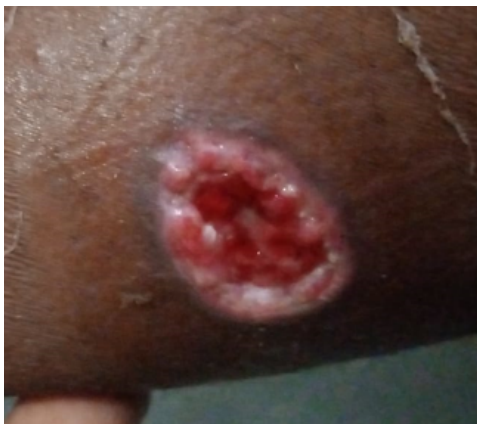

Day 8



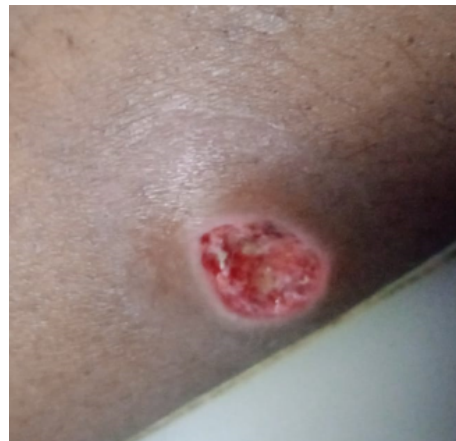

Day 15

