

CASE REPORT

AGE OF PATIENT	35 YRS
WOUND TYPE	ACCIDENT WOUND (NO DIABETIC)
AGE OF THE WOUND	3 MONTHS (BEFORE SYNERHEAL TREATMENT)
WOUND LOCATION	LITTLE ABOVE THE RIGHT TENNIS TOE
CURRENT TREATMENT	SEESKIN P & SYNERHEAL GEL

Day 1



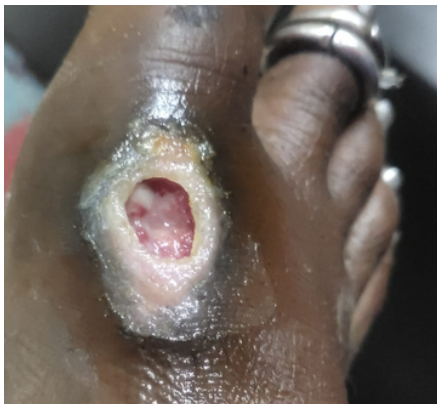

Day 7



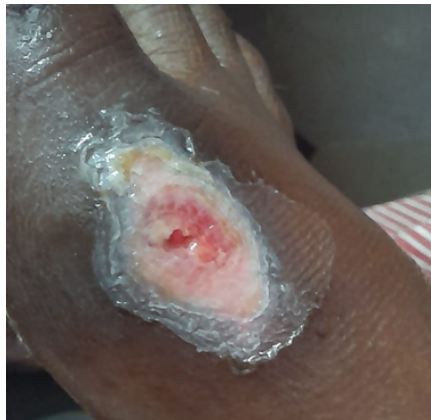

Day 11

