

Silvet Mint Shampoo with Hydrocortisone

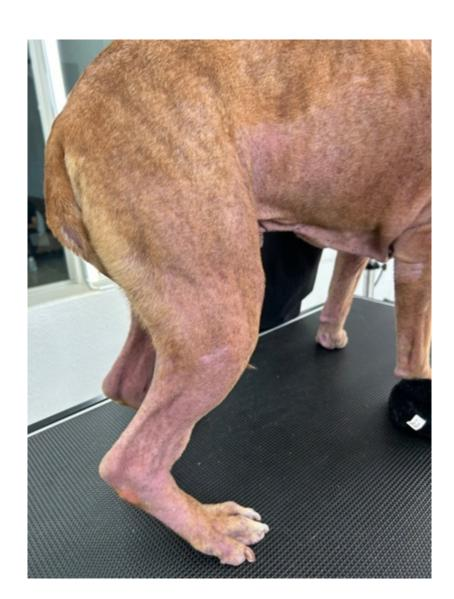

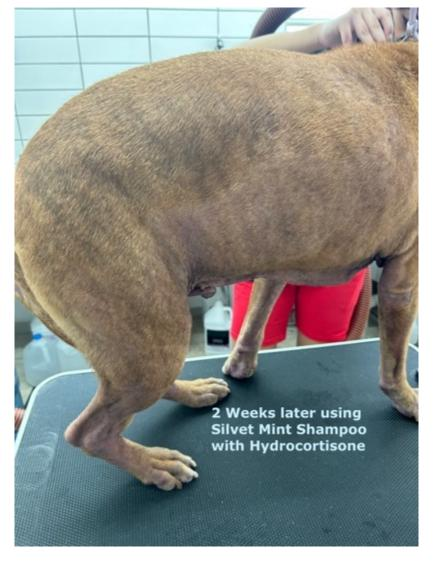

Silvet Advanced Otic with Hydrocortisone



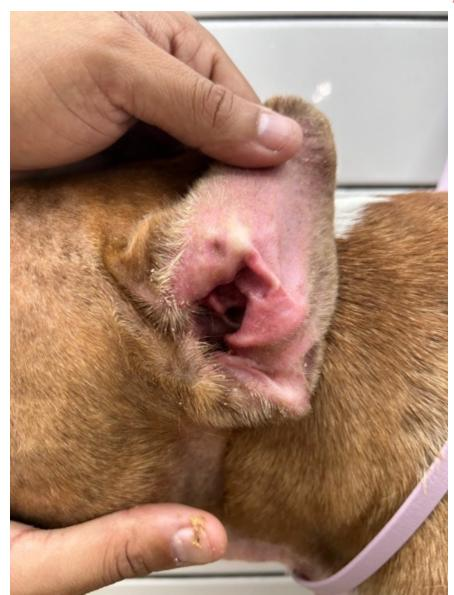

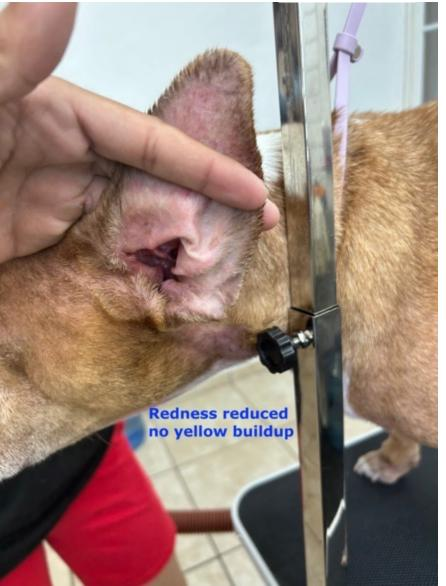

Silvet Triple Action Herbal Shampoo with Hydrocortisone

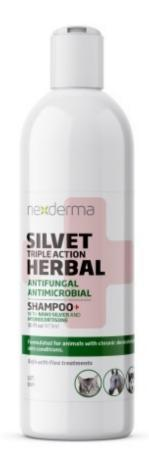

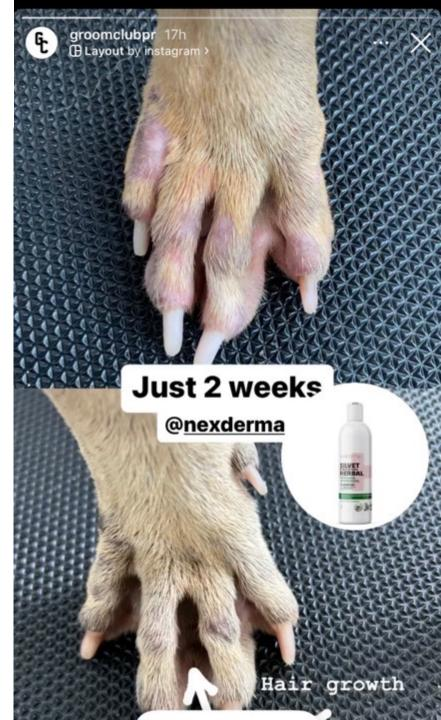



Was on antibiotics and steroids nothing helped. Began **Silvet Spray** and **Stem Gel** 2x daily healed within 2 weeks.

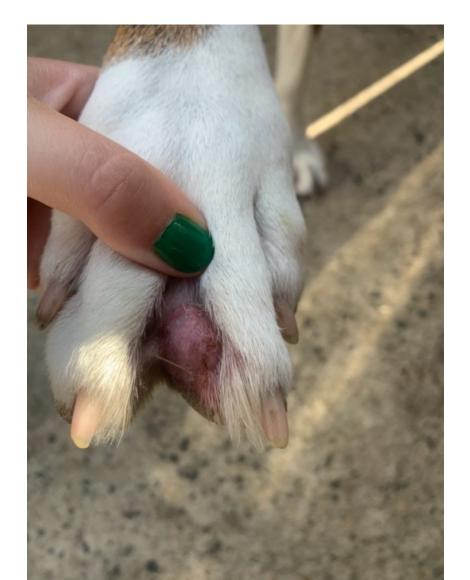

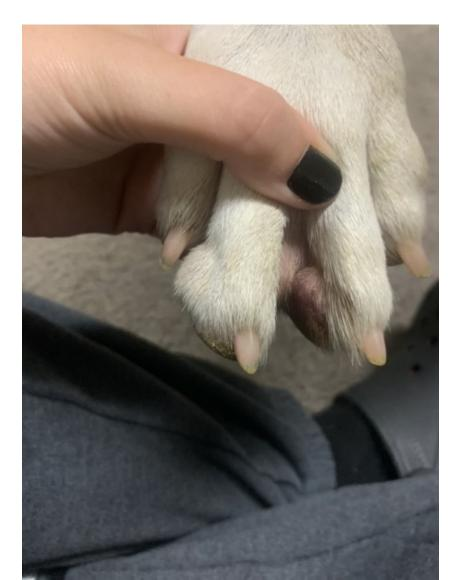

Jessica Cooper Paramount Pet Grooming Kalamazoo, MI



Applied Stem gel, let sit 1 min, Sprayed Silvet Spray onto a wipe and wiped eye

Wednesday November 2, 2022



Chronic issue for 3-4 years, Stem Gel, Silvet Spray and Silvet Wipes Helped to clear

Recheck Wednesday November 30, 2022









4/12/23 - Frenchy, whose vagina area extremely inflamed for 3 month. She suffers from recurring yeast infections, the medicines her vet is giving her aren't working, I was hoping your product would!

Nexderma recommended - **Silvet spray** 1st and follow up with Nexderma **Stem Gel** 2x per day.

4/23/23 – "The Silvet Spray and Stem Gel have changed our lives!!!"

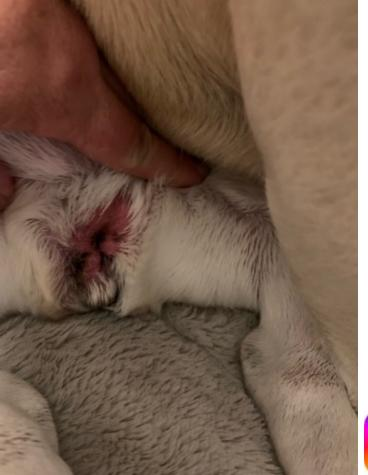

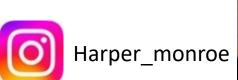

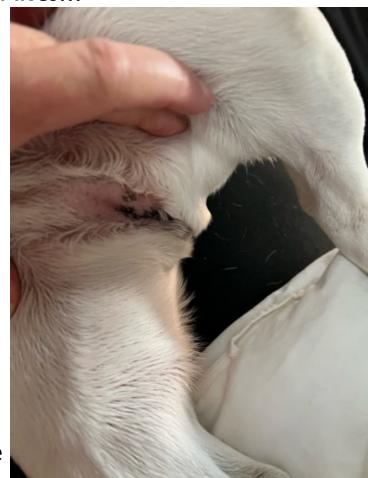

catfixernycatrescue Are you ready for another miracle rescued cat?

I'm in shock this time of how fast his skin it's starting to heal after applying Stem Gel @nexderma 3 X daily for the last few days!

Zorbium is still a little congested, has little appetite but slowly improving with the meds the Vet prescribed, lots of TLC and kisses.

The typical "Baby Lindo" care I give to all my rescues and foster kids.

Results like his brings so much joy to my life.

This is why I do whatever to help the injured cats/dogs.

With patience, love, knowledge and the right tools/meds, they'll recover.

Right now he will continue his meds and being syringe fed to make sure he gets the nutrition he needs.

I'm looking forward to his complete recovery and the day he'll go to a forever loving home.

Please check out Zorbium's Amazon Wishlist from the Linktree link on my front page. Please donate an item or two if you can.

catfixernycatrescue

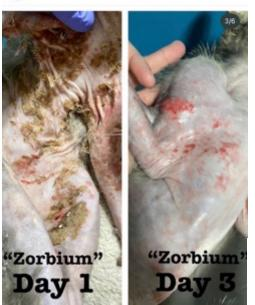

June 2023 Catfixerny Rockaway Beach, NY











10 Days of treatment **STEM GEL** 3x daily

June 2023 Catfixerny

Rockaway Beach, NY

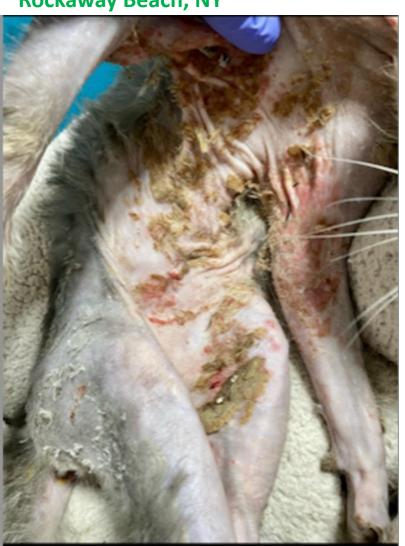

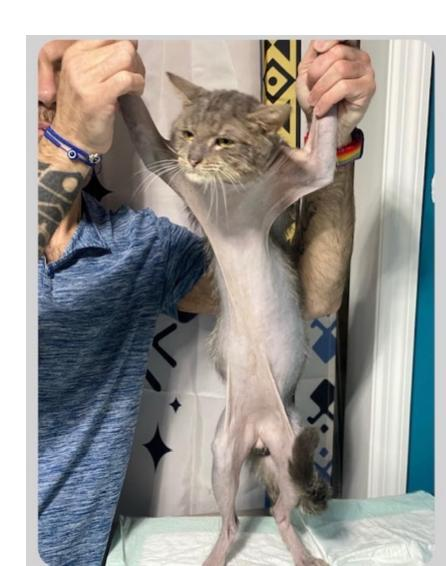



Maggie a 3 yr old Golden Retriever.

No history of skin or dermatological issues.

O used SILVET SPRAY 1x daily.

Within first 1/2 hr Maggie stopped licking the infected area.

Within 4 days scabbed over and no further inflammation.

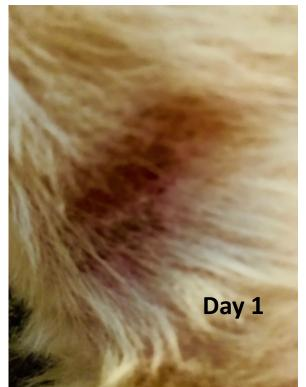

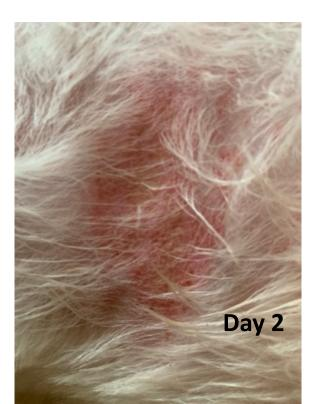

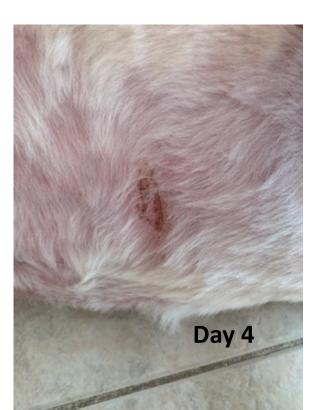

Golden Retriever age 3, no history of ear problems. Presented with an ear that was red, inflamed, and had a smell of yeast. Silvet Spray treated 2x daily morning and evening.

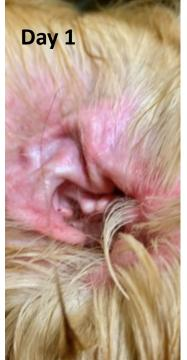

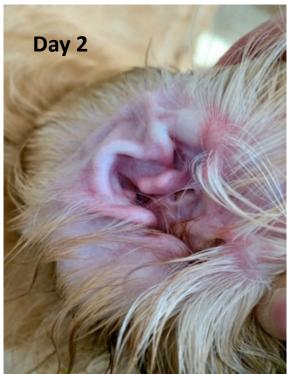

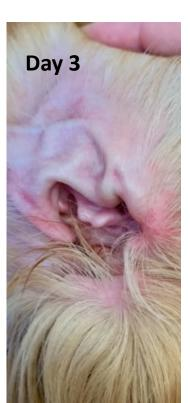

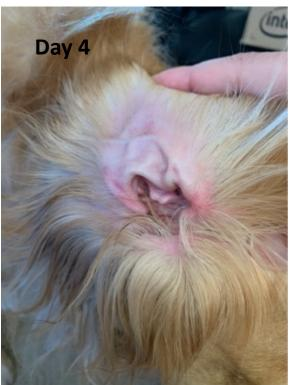

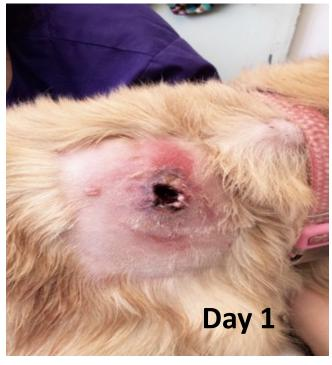

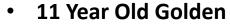

- Acutely ruptured, infected cyst above shoulder
- Treated with Zeniquin and Carprofen PO
- Topical Cleansing with Betadine and applied STEM GEL 1x daily
- Completely Healed within 21 Days

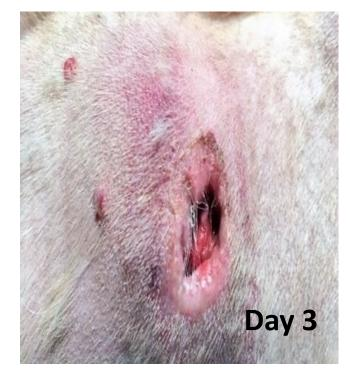

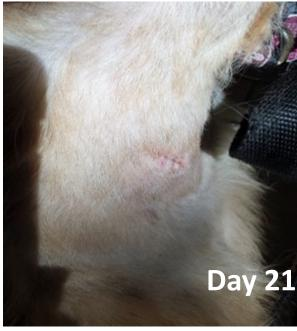

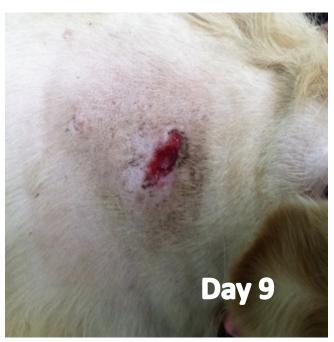

12 year old male neutered indoor cat
Presented for 1 week duration of wound on top of head
No Meds Prior
Received injection of Convenia
Owner - applied SILVET & STEM GEL 2x daily

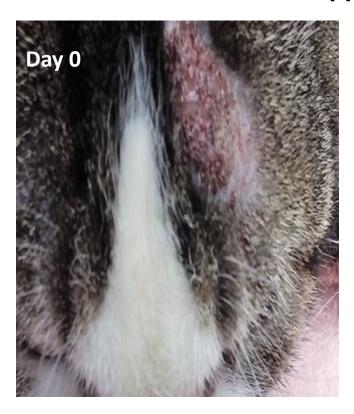

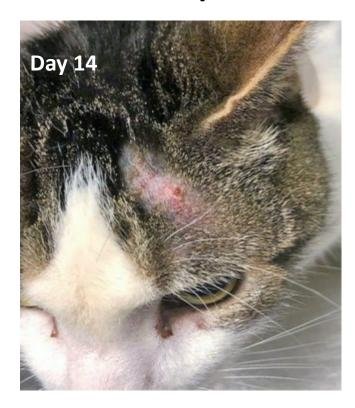



13 Year old Female spayed indoor cat Severe over grooming inner thigh STEM GEL applied Cat also received Depo Medrol and Convenia injections

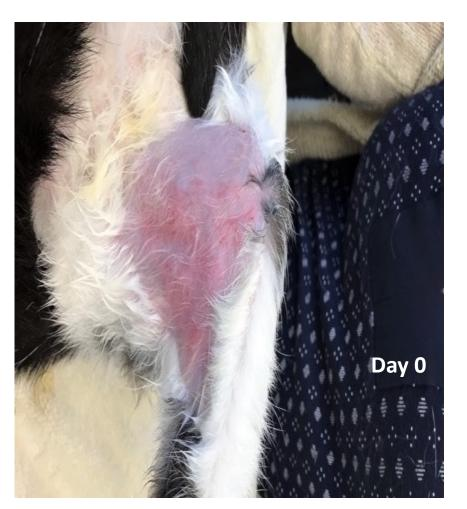

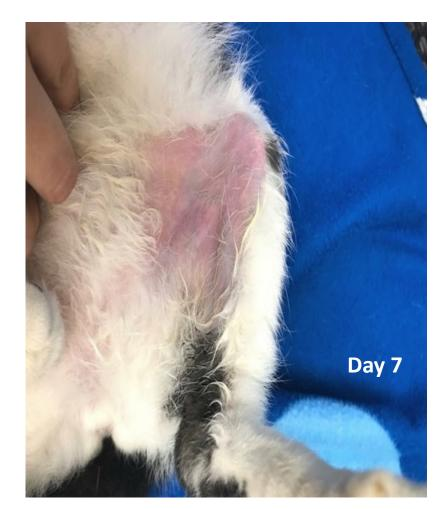

Silvet Toothpaste



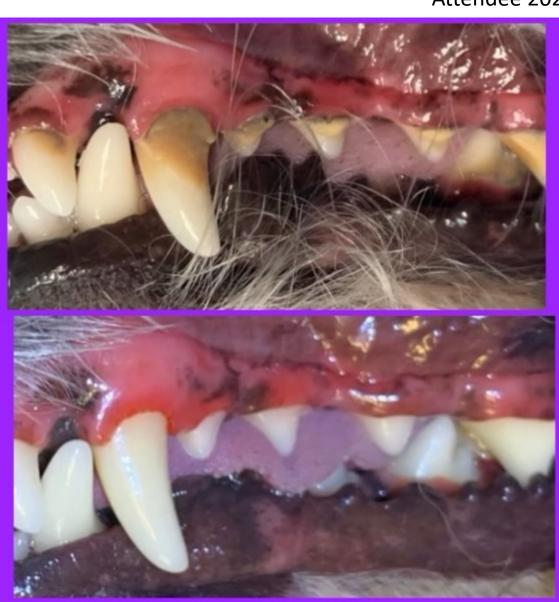

Kim Buckman | Office Manager | 4S Equine | Rome, Texas

"Initial injury July 25th. He laid down to roll and rolled all the way over and stuck his foot in the bottom line of slick wire in his paddock. I did not put Stem Gel on it the first time I bandaged it. July 28th was the second pic when the proud flesh was growing and I took the first bandage off and decided to put the Stem Gel on. July 31st was the 3rd bandage change and just 3 days after I put Stem Gel on for the first time. The regression of proud flesh was pretty remarkable". July 2020

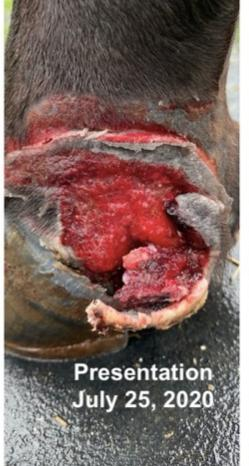

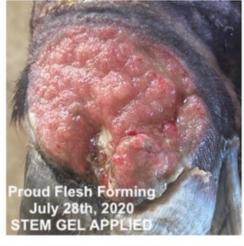



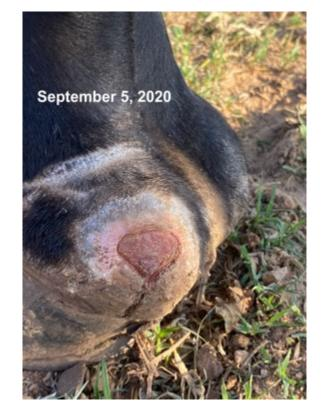





Nexderma is thrilled when Happy Customers share their pictures of success with us.

Equine Therapist who uses multiple modalities to achieve goals. She was thrilled with the results and is back running her horse. November 24, 2020

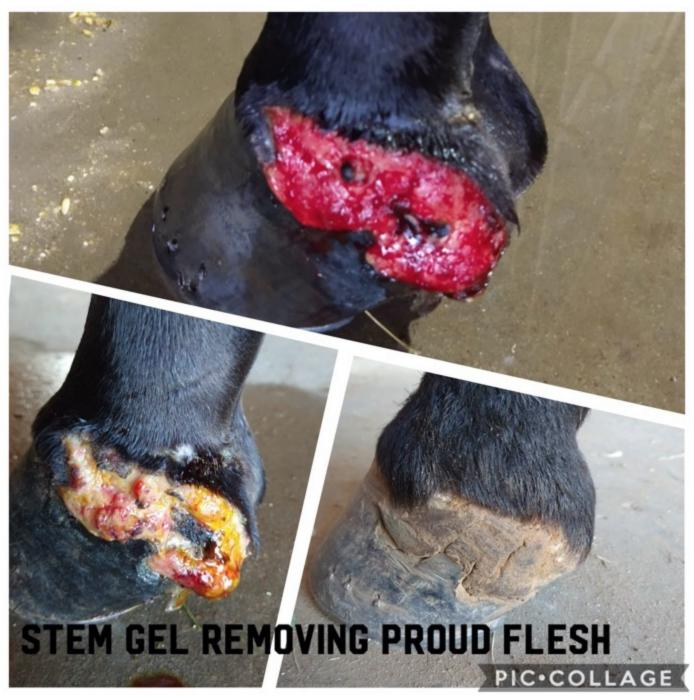



Another Happy Customer

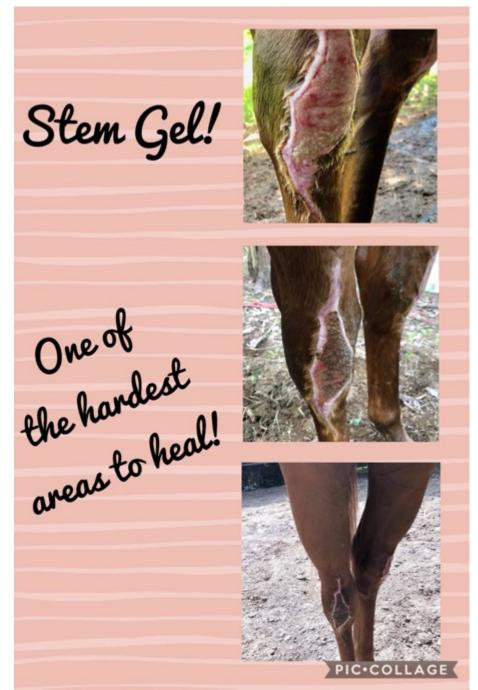

Hoping Stem Gel is the miracle it usually is!

My son is entered in his first youth rodeo tonight. We went for a lesson yesterday with his coach, Clint Cooper. I was helping him boot up his horse and found a abscess on his RH coronary band. Ugh! Took him home, soaked it in Epsom Salt and warm water, scrubbed it, clipped the hair back, used Silvet Spray, Stem Gel, Magna Paste & wrapped it. I will be pulling the wrap off in a few hours hoping he's better!

W D O V

nexderma

It worked. I waited as long as possible to pull the hoof bandage off on Wednesday and he was sound and we were able to haul to the rodeo.



Shot Of Patron, Stallion
I applied Stem Gel, Silvet
and Magna Paste with
hoof bandage



Kim



