

THUNDERSTRUCK ENDOSCOPY NOTES

June 16th, 2025

On June 16th, 2025 Thunderstruck showed mild lymphoid hyperplasia (upper respiratory tract), moderate feed residue present in stomach, several chronic moderate to large deep ulceration along the entire margo plicatus extending as high as cardia/esophageal opening and diffuse sloughing higher than cardia (grade 4), several linear diffuse erosions throughout glandular with surrounding hyperemia, one moderate to large size raised fibrinosuppurative lesion at pyloric antrum, duodenum is unremarkable.

THUNDERSTRUCK ENDOSCOPY NOTES

August 1st, 2025

On August 1st, 2025 Thunderstruck has shown several pin point ulceration at margo plicatus (grade 2), fibrinosuppurative lesion at antrum of pylorus is present but appears to be healing. This horse had significant improvement shown.

June
16th



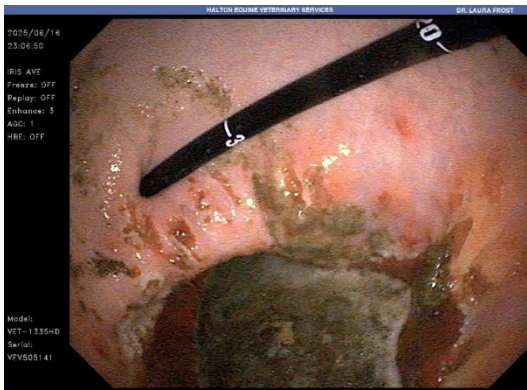

August
1st



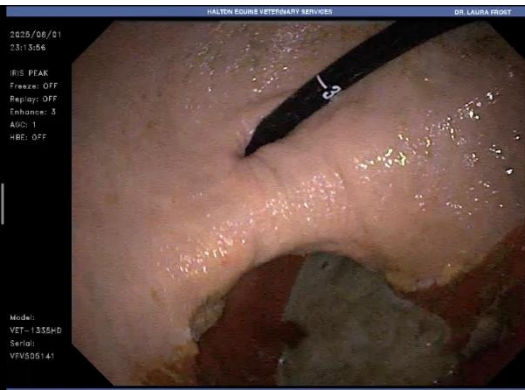

June
16th



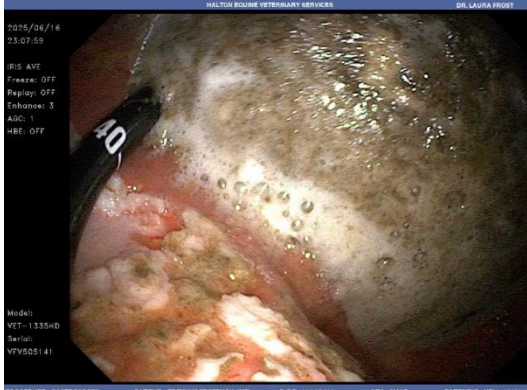

August
1st



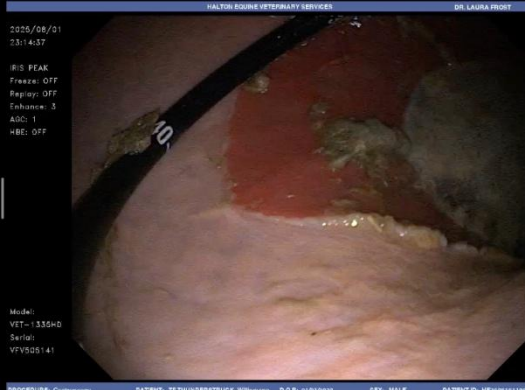

June
16th



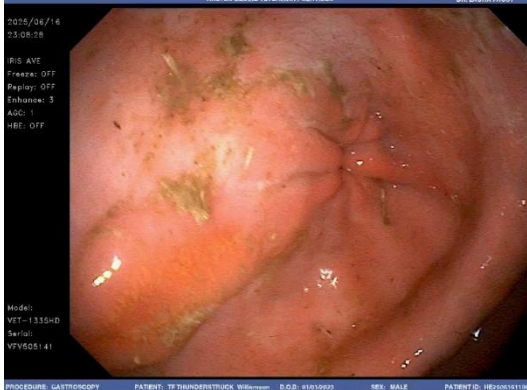

August
1st

