Case Studies Surgical

Double Cut Mastectomy

Case Study 1

A 28-year-old presented themselves for a chest masculinization. Dr. Dool and the patient decided on a chest masculinization with double cut mastectomy with no grafts and sculpting.

Before

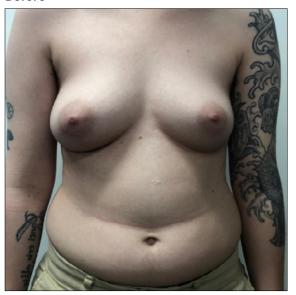

After

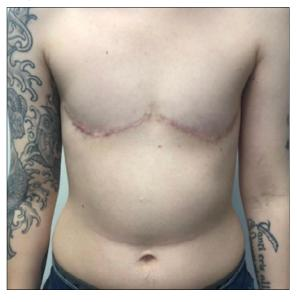

Case Study 2

A 28-year-old presented for consideration of chest masculinization. Dr. Dool and the patient decided on a double cut mastectomy with free nipple graft approach.

Before

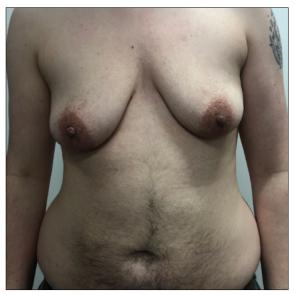

After

