Case Studies Surgical

Breast Augmentation

Case Study 1

A 28-year-old patient presented themselves for breast augmentation. The patient desired a full projection. The patient desired a D cup, Dr. Dool and the patient decided on a 415 full projection.

Before

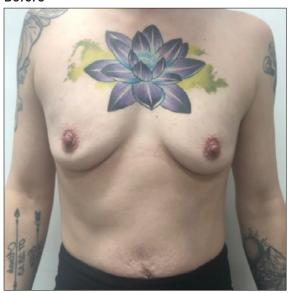

After



Case Study 2

A 25-year-old presented themselves for aesthetic breast augmentation. Dr. Dool and the patient decided on a smooth round 335 high projection above the muscle.

Before

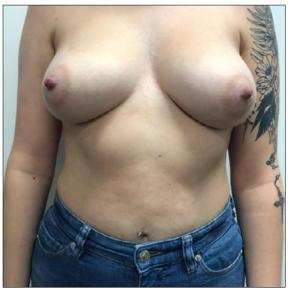

After

