

## Arm Lift

36-year-old patient presented themselves 3 years after sleeve gastrectomy with a weight loss of 140 pounds. The patient was left with the functional consequences of loose skin causing intertriginous rash, pain and dysfunction. Dr. Dool and the patient decided to proceed with a traditional brachioplasty.

### Before



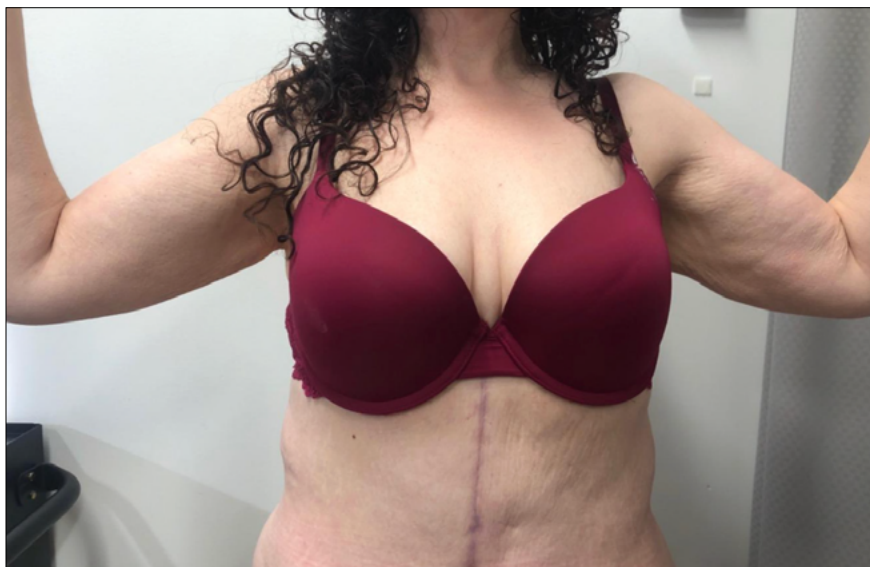

### After

