

LONG-TERM FOOT WOUND



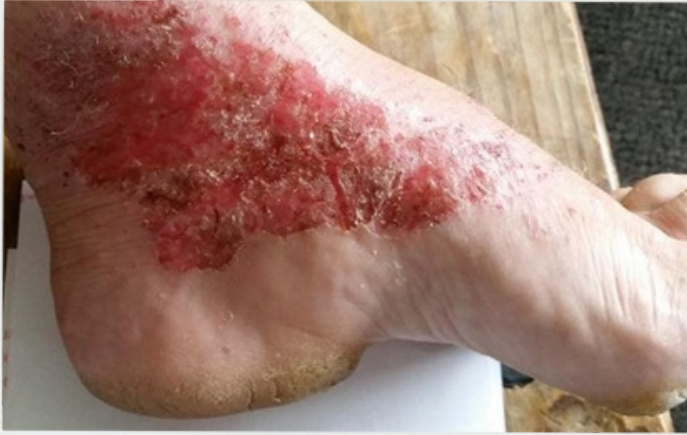

BIOPTRON 
HYPERLIGHT THERAPY SYSTEM By Zeltia Group

Laura Flanders
Foot wound with Biopton Treatment
26 Dec 2019 to 4 January 2020

Wound is 7 years old and has prevented
Laura working as a Chef since January 2013
Photo taken before treatment started 26
December 2019:



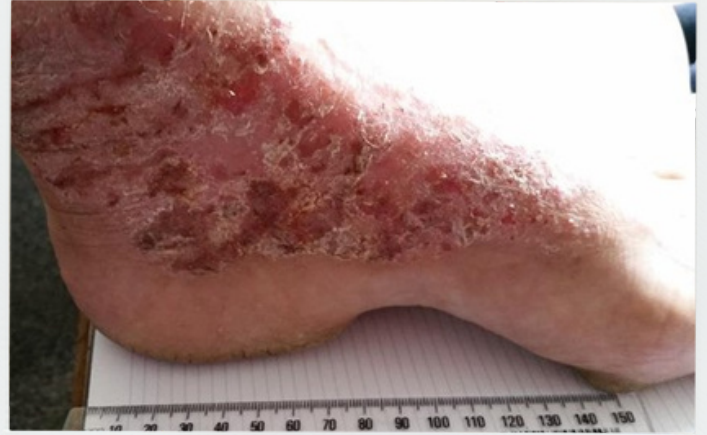

BIOPTRON 
HYPERLIGHT THERAPY SYSTEM By Zeltia Group

Treated daily with Biopton Medical Light
Therapy 26, 27, 28, 29 December
Treated daily with Biopton Medical Light
Therapy 3, 4 January 2020
Six treatments within 10 days

Photo taken after six treatments on 4
January 2020