

CAT ECZEMA ON NOSE



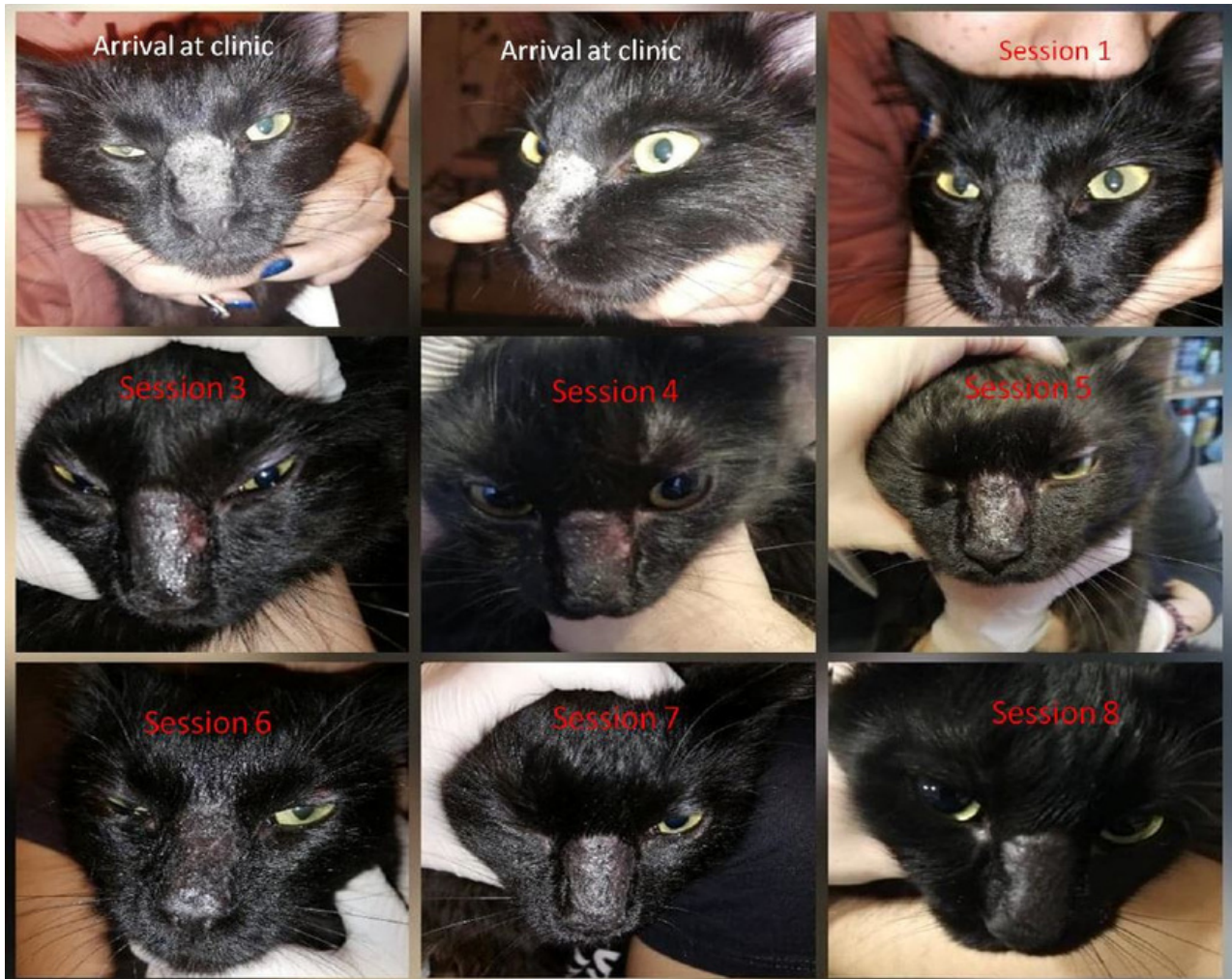

In February 2019, a cat came to the clinic with eczema on the upper nose. The microbiological scaling of the crusts was performed and the following pathogens were detected: *Malassezia* spp., *Alternaria* spp., *Rhizomucor* spp. and *Microsporum* spp.

Dr. Slate started treatment with Bioptron polarized light using the color purple and the results were visible after the first session. After 10 sessions of Bioptron light therapy, the cat had a full recovery without relapse.

Veterinary Dr. Oana Alexandra Slate
Clinic in Bucharest Romania