

# CollaClot™ - Haemostatic Collagen Sponge

## Case Study - Head Wound to Horse



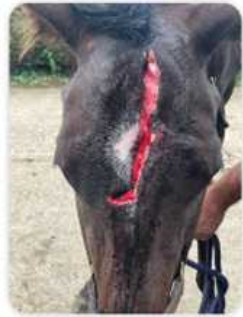

15.9.2021 - laceration to horse's head



15.9.2021 - Straight after stitch up



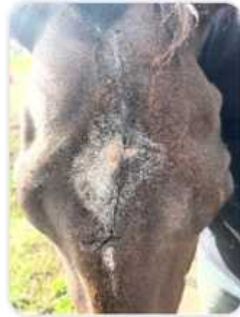

10 days after staples removed



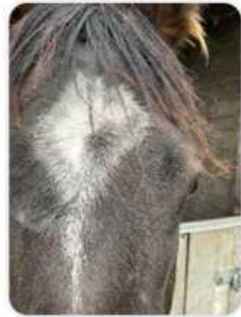

24.11.2021 - Very minimal scarring

Kate Hughes, a Royal Veterinary Nurse, owns a 3-year-old TB Filly, who had unfortunately suffered a deep laceration to the forehead. Upon using CollaClot™ Haemostatic Sponge, her filly was left with a very clean wound from which the sponge was easily removed from the wound site without pulling away the clot, meaning there was no re-bleeding from the site. A small drainage point was purposely left at the bottom of the wound but other than that, the wound has healed beyond all expectations and there was very minimal scarring after a 6-week period.

*"I couldn't be happier with this outcome. When I was faced with this large laceration on my own horse, I instantly went for the Colloclot™ dressing I received as a sample to try and placed it directly into the wound which was then removed at clean up. The bleeding stopped pretty much straight away, with no re-bleeding during the clean-up and stitch, and was surprisingly easy to remove from the wound, which made everyone's lives so much easier, as this little filly wasn't the most helpful of patients.*

*When it first happened, we were advised by the vet that due to the type of laceration there would be a high chance of wound breakdown and separation, but upon using the CollaClot™ product, both the vet and I were amazed by the minimal discharge the wound produced, how easy it was*

*to remove in one piece from the wound site, how easy it was to remove in one piece from the wound site, how well the product worked with no bleeding during clean up and stitch, and how the wound has healed."* **Kate Hughes REVN, RVN**



adapting to change, alternative thinking  
for medical equipment and supplies

✉ [info@twenty20hc.com](mailto:info@twenty20hc.com)

🌐 [www.twenty20hc.com](http://www.twenty20hc.com)

📞 023 8098 2020

Rownhams House, Betteridge Drive,  
Rownhams, Southampton SO16 8LS

